Pawlik A, Roczniak J, Sabatowski K, et al. Axillary access for left ventricle assist device during a percutaneous angioplasty. Pol Heart J. 2024.

Please note that the journal is not responsible for the scientific accuracy or functionality of any supplementary material submitted by the authors. Any queries (except missing content) should be directed to the corresponding author of the article.

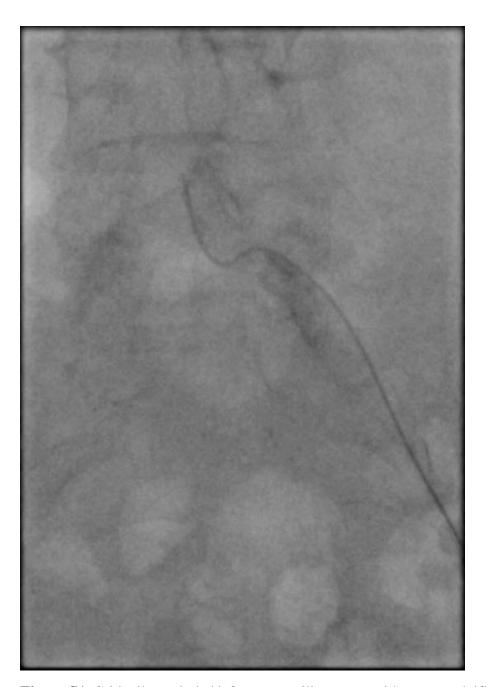

Figure S1. Critically occluded left common iliac artery with severe calcifications. Unsuccessful attempt of crossing with a guidewire

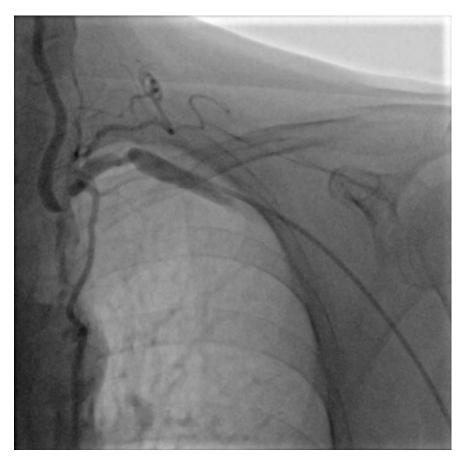

Figure S2. Severely narrowed left subclavian artery