

Supplementary material

Roczniak J, Chyrchel M, Pawlik A, et al. Multi-device complete revascularisation of severely calcified multi-vessel coronary artery disease with left ventricle support of Impella CP under Swan-Ganz catheter monitoring. Kardiol Pol. 2023.

Please note that the journal is not responsible for the scientific accuracy or functionality of any supplementary material submitted by the authors. Any queries (except missing content) should be directed to the corresponding author of the article.

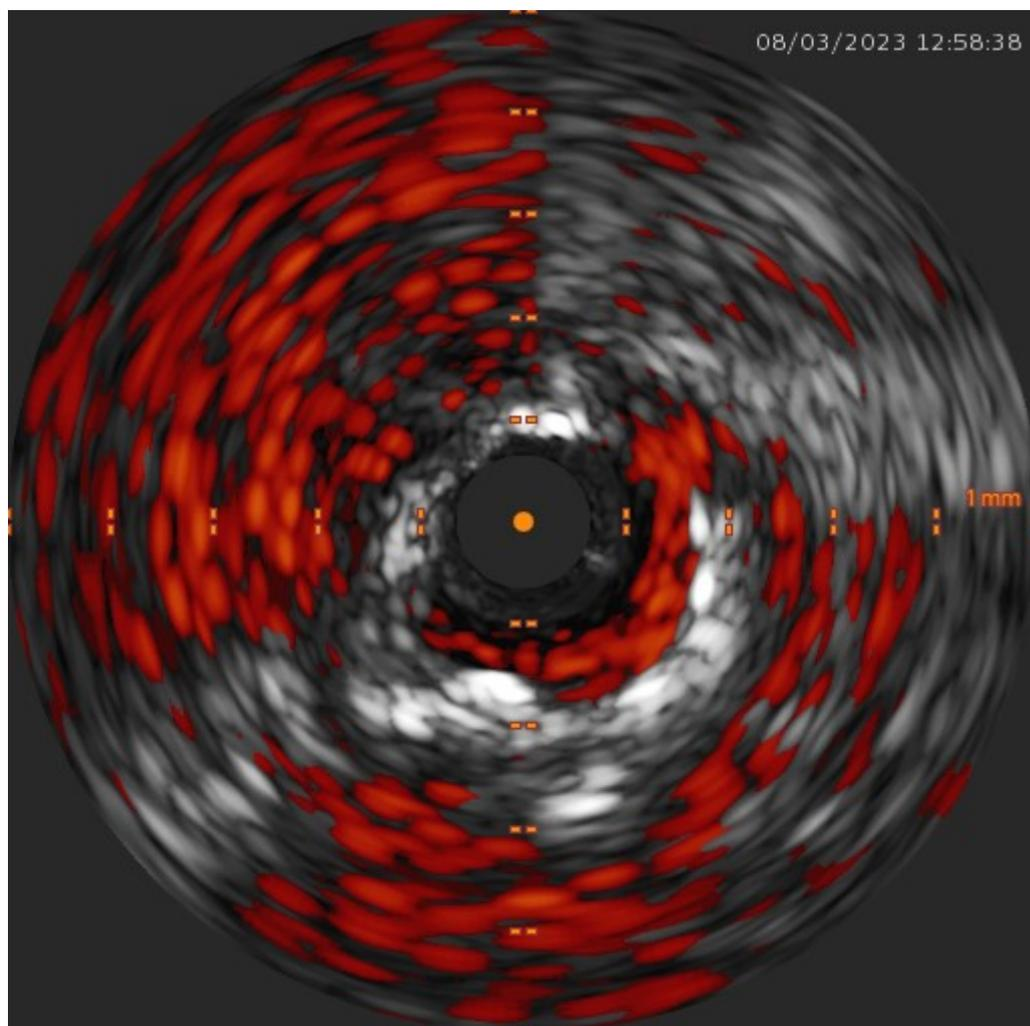

Figure S1. RCA initial IVUS. IVUS image demonstrating a narrow, highly calcified lesion in the proximal RCA (nearly 360° calcium)

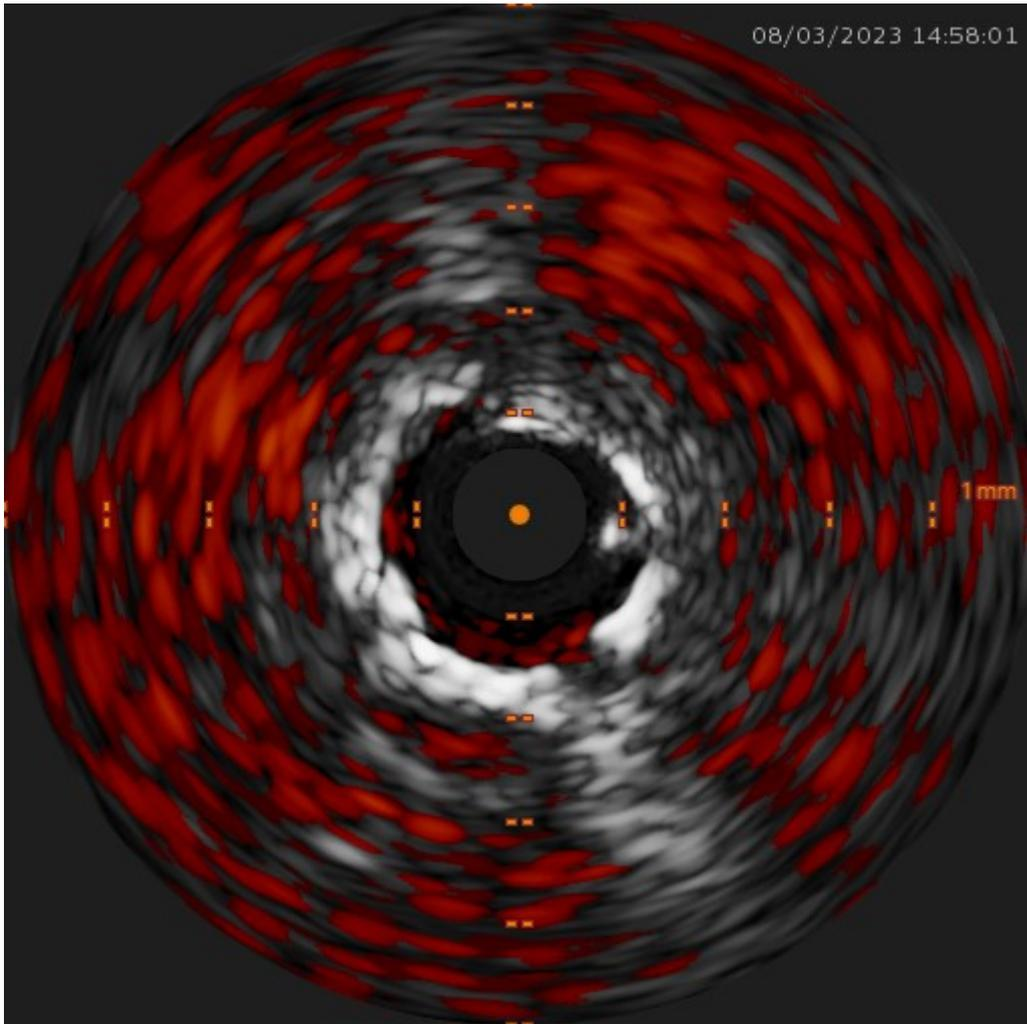

Figure S2. RCA initial IVUS. IVUS image demonstrating a narrow, highly calcified lesion in the proximal RCA (nearly 360° calcium)