*Supplementary material*

---

*Rosic M, Zdravkovic R, Komazec N, Rosic V. An unusual case of rare localization of papillary fibroelastoma on the upstream side of the tricuspid valve. Kardiol Pol. 2023.*

Please note that the journal is not responsible for the scientific accuracy or functionality of any supplementary material submitted by the authors. Any queries (except missing content) should be directed to the corresponding author of the article.



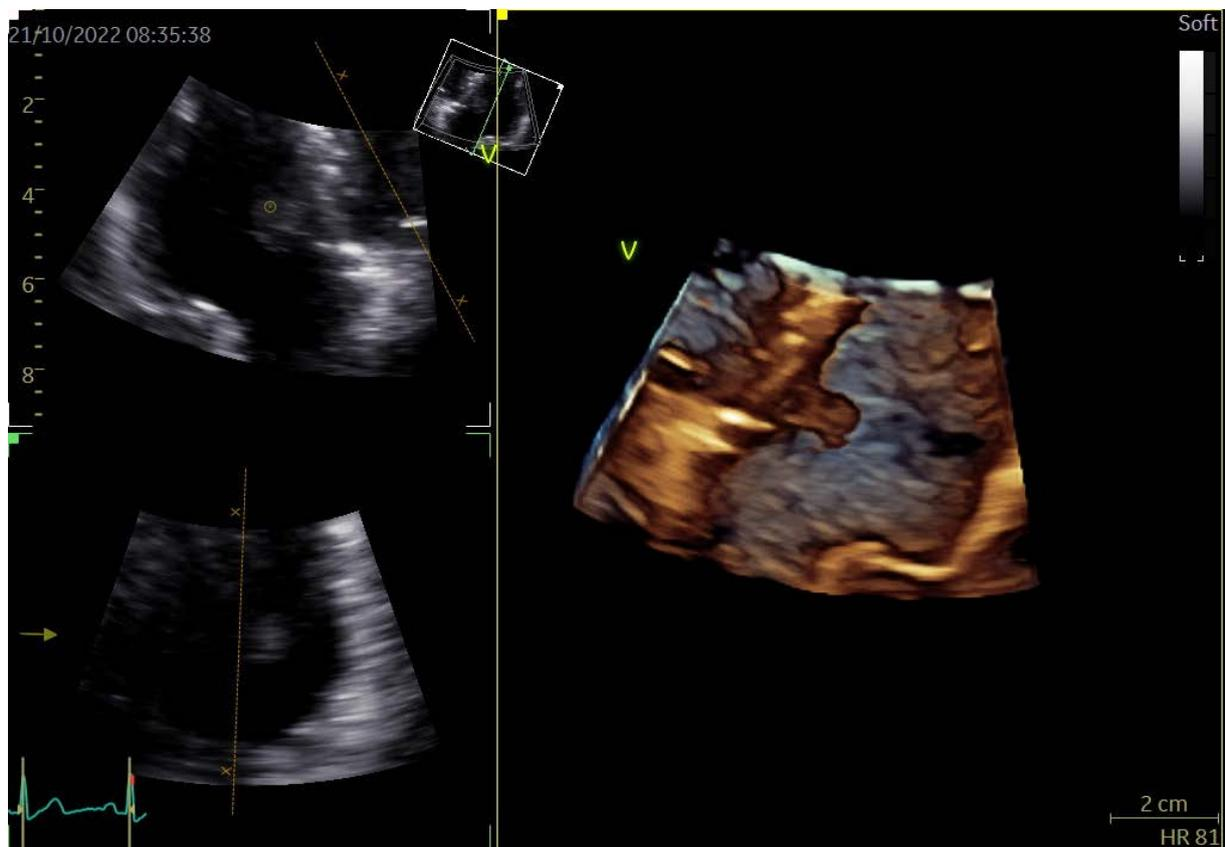

**Figure S1.**