

Supplementary material

Waligóra M, Suder B, Magoń W, et al. Staged treatment of carcinoid syndrome complicated with severe tricuspid regurgitation. Kardiologia Pol. 2022.

Please note that the journal is not responsible for the scientific accuracy or functionality of any supplementary material submitted by the authors. Any queries (except missing content) should be directed to the corresponding author of the article.



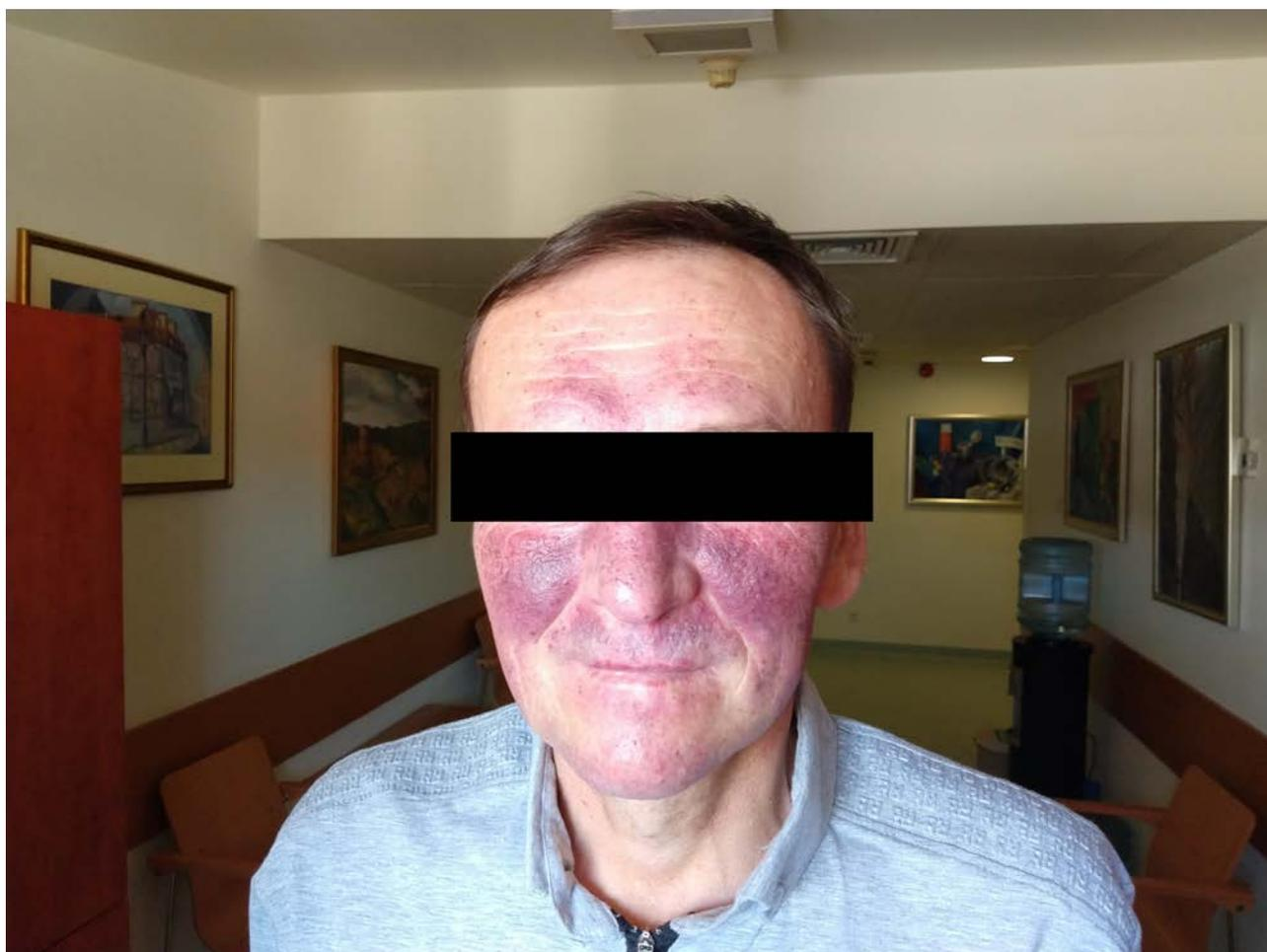

Figure S1. Persistent facial plethora on cheeks, forehead and chin in the course of advanced carcinoid syndrome