

Supplementary material

Aslan S, Demir AR, Çelik Ö, et al. Usefulness of membranous septum length in the prediction of major conduction disturbances in patients undergoing transcatheter aortic valve replacement with different devices. *Kardiol Pol.* 2020; 78: 1020-1028. doi:10.33963/KP.15538

Please note that the journal is not responsible for the scientific accuracy or functionality of any supplementary material submitted by the authors. Any queries (except missing content) should be directed to the corresponding author of the article.

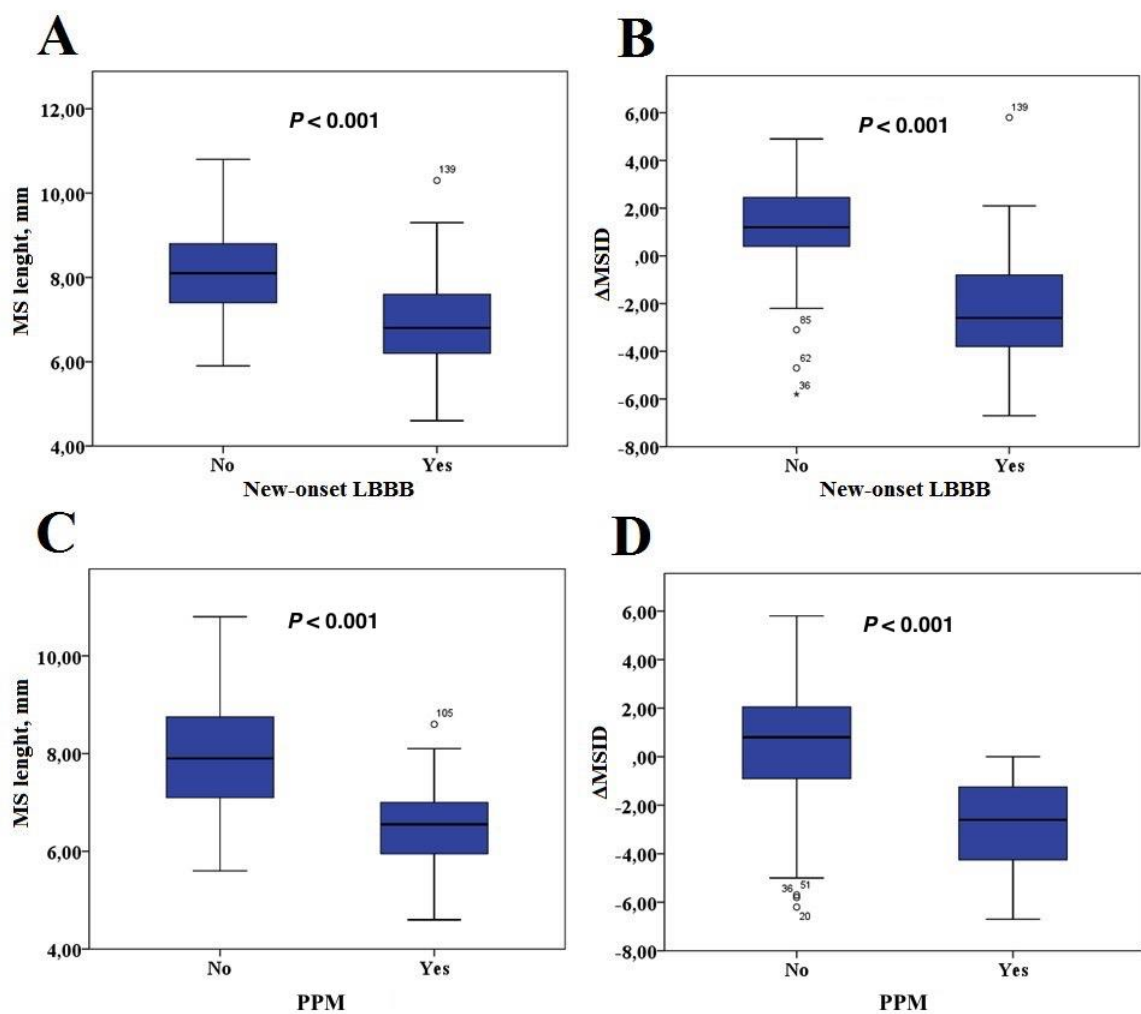

Figure S1. Box plot diagram of membranous septum length and Δ MSID in patients with and without new-onset left bundle branch block and permanent pacemaker.

Abbreviations: See Table 1.

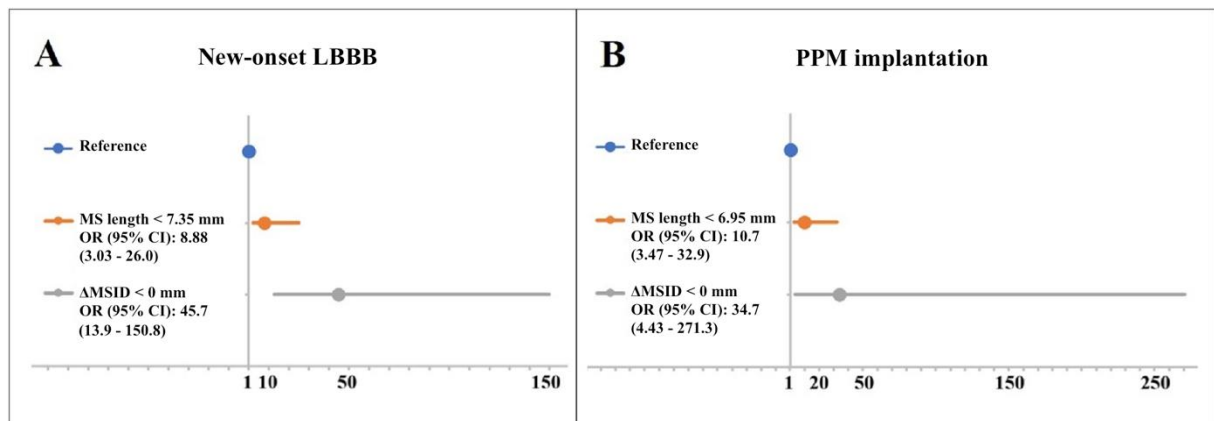

Figure S2. Risk assessment of the new-onset left bundle branch block and permanent pacemaker.

Abbreviations: See Table 1.