Supplementary material

Kuzemczak M, Whitehead NJ, Barolet A. Spontaneous conus branch occlusion mimicking anterior ST-segment elevation myocardial infarction. Kardiol Pol. 2020; 78: 588-589. doi:10.33963/KP.15288

Please note that the journal is not responsible for the scientific accuracy or functionality of any supplementary material submitted by the authors. Any queries (except missing content) should be directed to the corresponding author of the article.

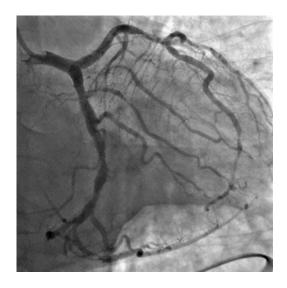

Figure S1. Left coronary angiography.

Video S1. Right coronary angiography demonstrating an acutely occluded conus branch.