

Supplementary material

Sazzad F, Kuzemczak M, Ghafoor N, Islam S. Aneurysmal coronary arteries with a giant coronary sinus fistula resulting in mitral regurgitation. Kardiol Pol. 2019; 77: 1198-1199. doi:10.33963/KP.15021

Please note that the journal is not responsible for the scientific accuracy or functionality of any supplementary material submitted by the authors. Any queries (except missing content) should be directed to the corresponding author of the article.

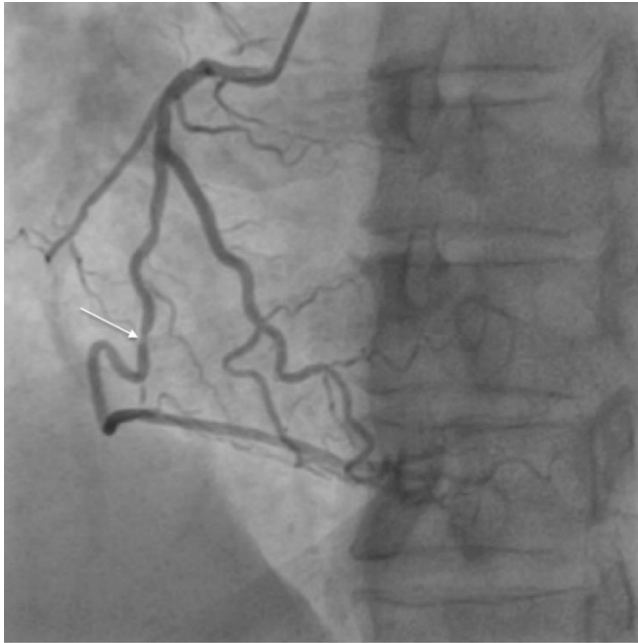

Figure S1. Right coronary angiography demonstrating a significant stenotic lesion (arrow).

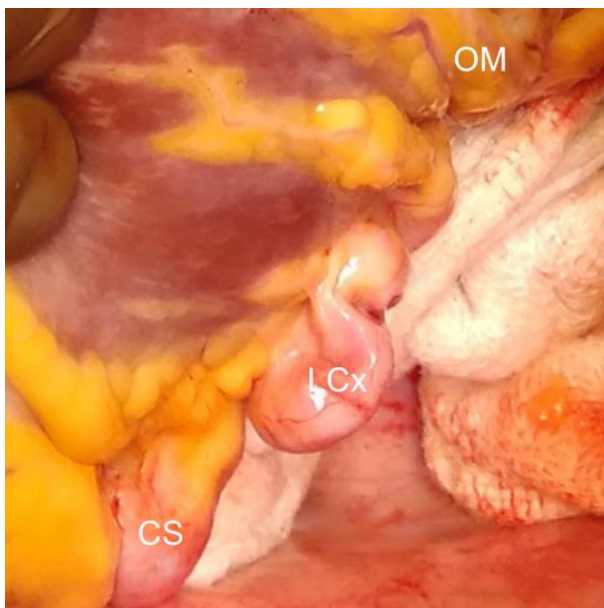

Figure S2. Intraoperative image of a fistula (CS-coronary sinus, LCx-left circumflex coronary artery, OM-obtuse marginal branch).