

## Supplementary material

---

*Ali Hillani, Marouane Boukhris, Maude Sestier, Samer Mansour, et al. How to convince the surgeon to revascularize the left main coronary artery? Kardiol Pol. 2019;77: 984-986. doi:10.33963/KP.14944.*

Please note that the journal is not responsible for the scientific accuracy or functionality of any supplementary material submitted by the authors. Any queries (except missing content) should be directed to the corresponding author of the article.

### SUPPLEMENTARY FIGURES



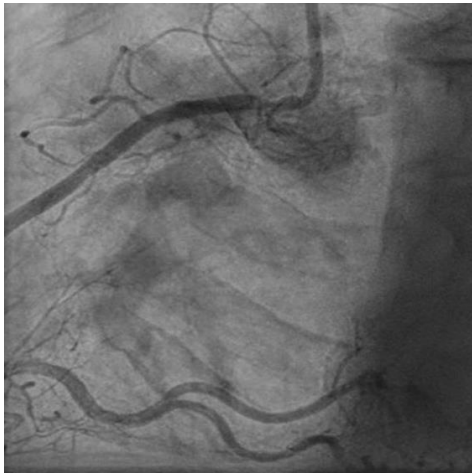

**Figure S1.** Left anterior oblique view showing significant ostial right coronary artery stenosis



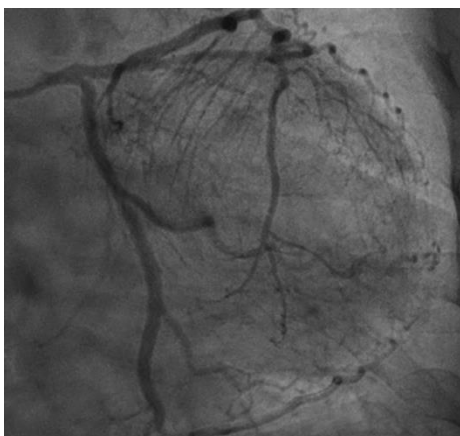

**Figure S2.** right anterior oblique caudal view showing nonsignificant plaque of ostial left main; left circumflex and obtuse marginal are free from stenosis.



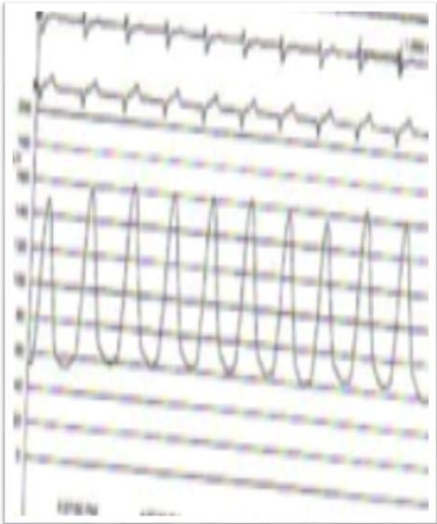

**Figure S3.** Aortic curve showed damping and wedged pressure when catheterizing left main.

#### **SUPPLEMENTARY VIDEOS**

**Video S1.** Right anterior oblique caudal view showing nonsignificant plaque of ostial left main

**Video S2.** Right anterior oblique cranial view showing nonsignificant plaque of ostial left main

**Video S3.** Left anterior oblique caudal (spider) view showing nonsignificant plaque of ostial left main