

Supplementary material

Ziółkowska L, Ciara E, Borowiec K, et al. Carvajal syndrome related to two distinct molecular variants in desmoplakin gene. Pol Heart J. 2024.

Please note that the journal is not responsible for the scientific accuracy or functionality of any supplementary material submitted by the authors. Any queries (except missing content) should be directed to the corresponding author of the article.

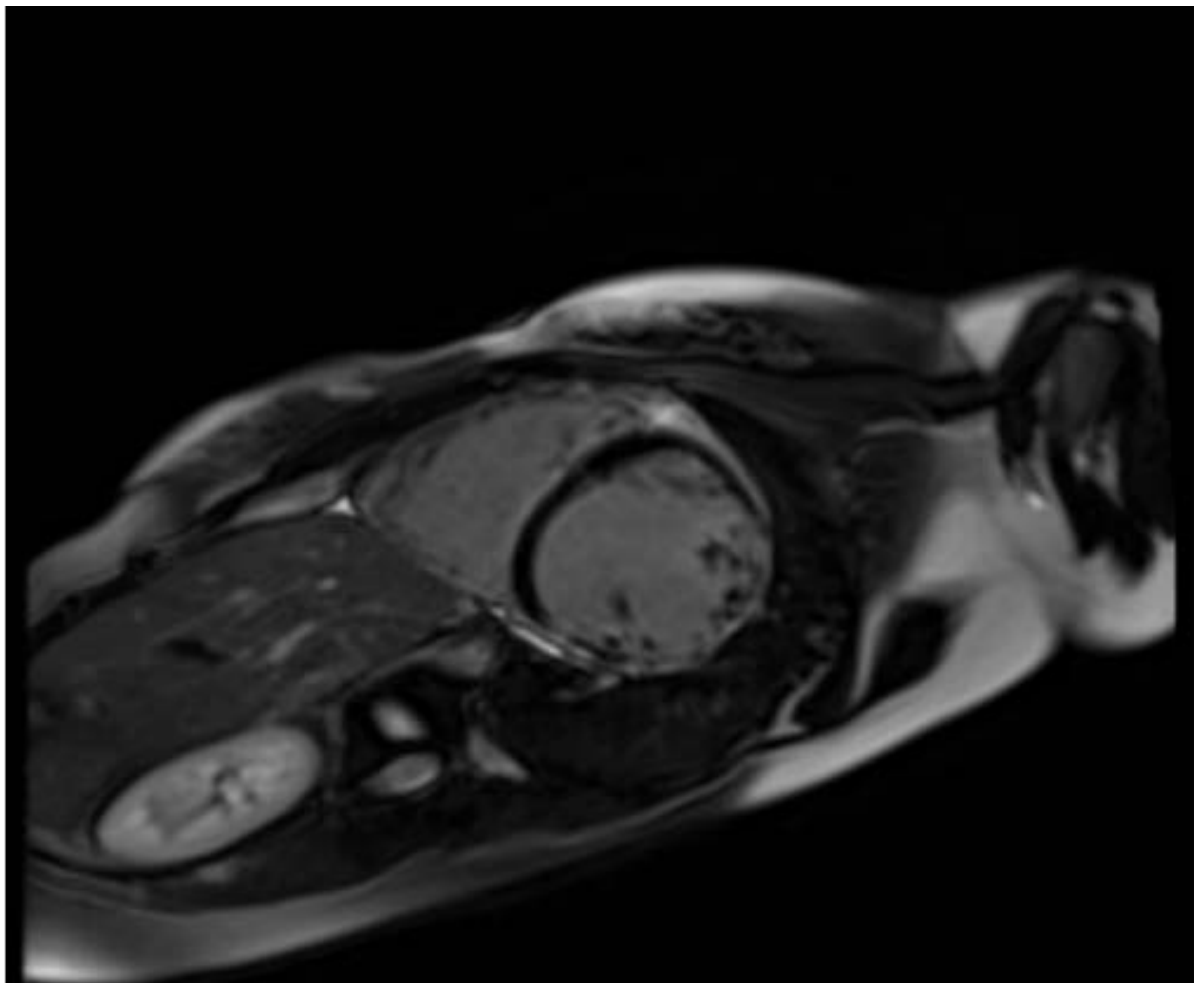

Figure S1. Cardiac magnetic resonance (CMR). Extensive subepicardial and intramural fibrosis of inferolateral left ventricular wall and subepicardial fibrosis in right ventricular wall (short axis view)

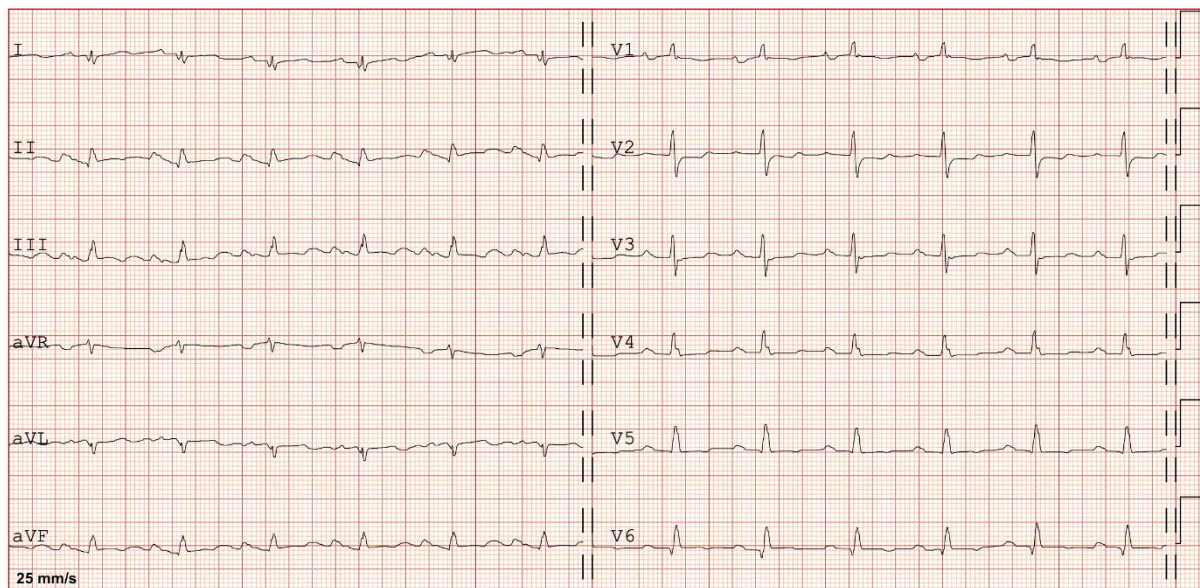

Figure S2. 12-lead electrocardiogram. Low voltage in limb and precordial leads, non-specific repolarization abnormalities