Supplementary material

Krawczyk-Ożóg A, Chyrchel B, Hołda MK, et al. Biannular atrioventricular valve disjunction as a potential cause of ventricular remodeling and subsequent cardiac arrest. Pol Heart J. 2024.

Please note that the journal is not responsible for the scientific accuracy or functionality of any supplementary material submitted by the authors. Any queries (except missing content) should be directed to the corresponding author of the article.

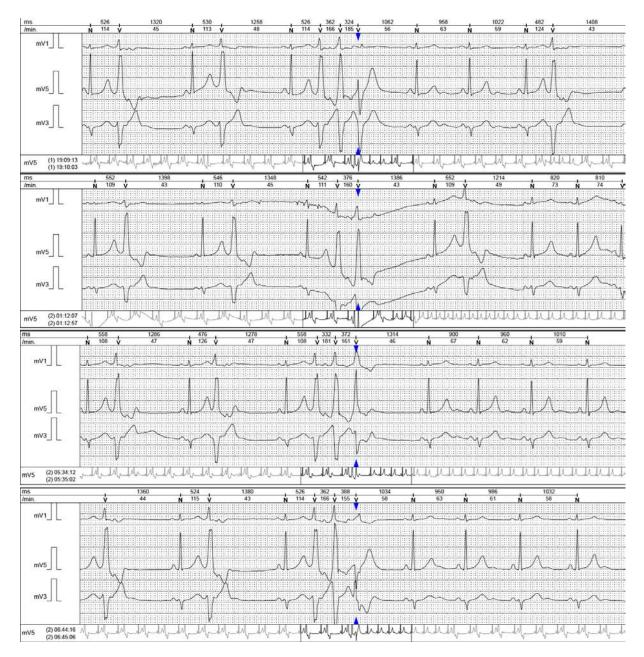

Figure S1. Holter electrocardiogram recording showing complex ventricular ectopy