

Melek Karakurt Eryilmaz¹, Talat Aykut², Mustafa Korkmaz¹, Mustafa Karaağaç¹,
Murat Araz¹, Mehmet Artaç¹

¹Department of Medical Oncology, Necmettin Erbakan University School of Medicine, Konya, Turkey

²Department of Internal Medicine, Necmettin Erbakan University School of Medicine, Konya, Turkey

Development of second primary multiple myeloma five years after treatment for limited-stage small cell lung cancer: a rare case report

Address for correspondence:

Dr. Mustafa Korkmaz
Necmettin Erbakan University School
of Medicine, Department of Medical
Oncology, Akyokuş, Konya, 42080, Turkey
tel: +90 5303834215
fax: +903322237849
e-mail: dr.musstafa@gmail.com

ABSTRACT

Introduction. The development of a second primary malignancy (SPM) following small cell lung cancer (SCLC) has been previously reported in the literature. Especially smoking-related malignancy coupling is well known. The development of multiple myeloma (MM) in long-term survivors after treatment for SCLC is unknown. Here, we report the first case in the literature who developed MM 5 years after treatment for limited-stage SCLC.

Case report. A 67-year-old male patient was diagnosed with limited-stage SCLC. After he received chemotherapy and radiotherapy, he was followed up without medication. He was admitted to the hospital with back pain and dyspnea 5 years after the diagnosis of small cell lung cancer. MRI revealed osteolytic lesions in the vertebrae. Laboratory testing revealed a markedly elevated serum IgA and an elevated serum beta-2 microglobulin level. Serum immunofixation revealed IgA lambda-type M-protein. Lambda excretion in urine immunofixation electrophoresis was observed. Bone marrow aspiration revealed the frequency of plasma cells to be 80% of all nucleated cells. Hence, the final diagnosis revealed IgA lambda free light chain MM. Treatment was given for multiple myeloma. In the follow-up, the patient experienced increased dyspnea and developed bilateral pleural effusion. The cytology sent from thoracentesis sampling was reported as plasmocyte-rich material. The patient fell into a coma and died in an intensive care unit.

Conclusion. We presented the development of MM 5 years after treatment in a patient with SCLC who were treated for one year and then followed up with stable findings. It should be kept in mind that a patient with SCLC who is a long-term survivor and presents with back pain may have developed a primary malignancy originating from bone marrow rather than a bone metastasis. Patients should be advised smoking cessation after the treatment and diagnosis of SCLC. Also, the patients with SCLC who are long-term survivors should be closely monitored for the development of SPM.

Key words: small cell lung cancer, multiple myeloma, second primary malignancy

Oncol Clin Pract 2021; 17, 5: 232–235

Oncology in Clinical Practice
2021, Vol. 17, No. 5, 232–235
DOI: 10.5603/OCP.2021.0030
Copyright © 2021 Via Medica
ISSN 2450–1654
e-ISSN 2450–6478

Introduction

Small cell lung cancer (SCLC) is a high-grade neuroendocrine tumor that represents about 15 percent of all lung cancers. Nearly all patients with SCLC

are current or former smokers [1]. Multiple myeloma (MM) is a hematologic malignancy characterized by the infiltration of bone and bone marrow with neoplastic plasma cells and the extensive presence of monoclonal Ig or light chains in serum or urine [2]. Second primary

Received: 08.08.2021 Accepted: 13.08.2021 Early publication date: 25.10.2021

This article is available in open access under Creative Commons Attribution-Non-Commercial-No Derivatives 4.0 International (CC BY-NC-ND 4.0) license, allowing to download articles and share them with others as long as they credit the authors and the publisher, but without permission to change them in any way or use them commercially.

malignancy (SPM) associated with smoking was found to be high in patients with lung cancer. The concomitance of a malignancy originating from plasma cells such as multiple myeloma and SCLC has not been described in the literature. In this case report, we present the development of multiple myeloma following SCLC treatment.

Case presentation

A 67-year-old male patient was diagnosed with limited-stage SCLC in January 2012, proven by thoracic and abdomino-pelvic computed tomography (CT) scan and right supraclavicular lymphadenopathy biopsy. The patient had no history of other medical comorbidities. The patient had a smoking history of 48 pack-years until the moment of diagnosis. He was treated with four cycles of cisplatin + etoposide combination chemotherapy (cisplatin 80 mg/m² intravenous (iv) infusion on D1, etoposide 100 mg/m² iv infusion on D1–3, repeated every 3 weeks) along with concurrent thoracic radiotherapy. In July 2012, he was treated for nine weeks of weekly topotecan (4 mg/m² iv infusion on D1, D8 and D15, repeated every 28 days) followed by six cycles of cyclophosphamide + doxorubicin + vincristine (cyclophosphamide 1000 mg/m² iv infusion on D1, doxorubicin 40 mg/m² iv infusion on D1, vincristine 1 mg/m² iv infusion on D1, repeated every 3 weeks) chemotherapy due to progression of lesions in the lung. After treatment, the lymph nodes in the cervical region disappeared, and the soft tissue mass in the right paratracheal area was markedly regressed in comparison with previous imaging. With these findings, the patient was monitored without drug treatment. There was no cigarette use during the one year when the patient received chemotherapy. However, he started to smoke again six months after the end of the treatment (one pack of cigarettes a day. In the last follow-up imaging performed in May 2017, the findings of stable disease were persisted. He was admitted to the Medical Oncology Department with back pain and dyspnea in August 2017. He had back pain for about two months and did not respond to painkillers. The physical examination revealed diffuse rhonchus in both lungs. Other vital signs and the physical examination were normal. Laboratory tests performed are displayed in Table 1. Bone marrow biopsy, serum protein electrophoresis and thoracic and lumbar magnetic resonance imaging (MRI) were done to rule out metastatic deposits in the patient and to know the cause of pancytopenia, hypercalcemia and elevated erythrocyte sedimentation rate (ESR). MRI revealed osteolytic lesions in the vertebrae (Fig. 1). Laboratory testing revealed a markedly elevated serum immunoglobulin (Ig) A (IgA) level (59.3 g/L, reference range: 0.7–4 g/L) and an elevated serum beta-2 microglobulin lev-

Table 1. Serum laboratory levels and protein electrophoresis

Parameter	Level	Normal range
WBCc	3.6 × 10 ³ /uL	(4–10)
Neu	1.86 × 10 ³ /uL	(1.5–7.3)
Hb	8,5 g/dL	(12.1–17.2)
Plt	97 × 10 ³ /uL	(150–400)
Sedimentation rate	> 140 mm/hour	(0–20)
Ure	31 mg/dL	(15–44)
Cre	1.17 mg/dL	(0.72–1.25)
Na	142 mmol/L	(136–145)
K	4.8 mmol/L	(3.5–5.1)
Ca	11.47 mg/dL	(8.4–10.2)
Total protein	7.8 mmol/L	(3.5–5.1)
Albumin	2.2 g/dL	(3.5–5)
The rates of protein electrophoresis		
ALBUMIN	31.11%	(55.8–65)
ALFA1	4.37%	(2.2–4.6)
ALFA2	8.08%	(8.2–12.5)
BETA	22.40%	(7.2–14.2)
GAMA	34.04%	(11.5–18.6)



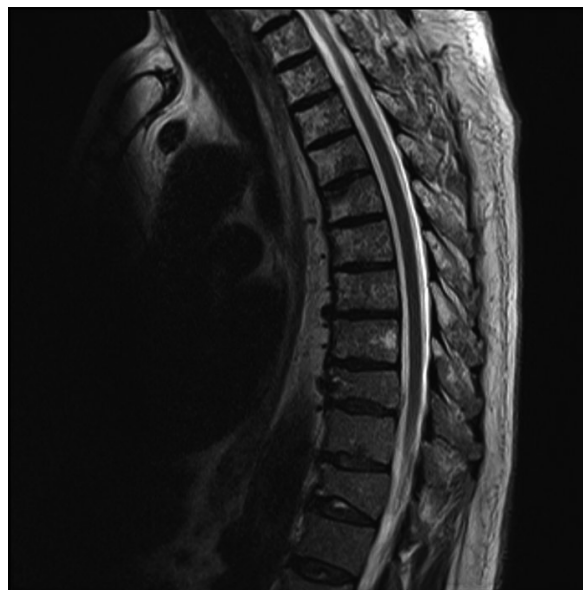

Figure 1. Sagittal magnetic resonance imaging with multiple bone osteolytic lesions of the cervical and thoracic spine

el (5.33 mg/L, reference range: 0.97–2.64 mg/L) (Tab. 2). Serum immunofixation revealed IgA lambda-type M-protein. Lambda excretion in urine immunofixation electrophoresis was observed. Bone marrow aspiration revealed the frequency of plasma cells to be 80% of all nucleated cells. Microscopic examination and flow cytometric analysis of bone marrow aspirate revealed

Table 2. Serum immunoglobulin levels

Parameter	Level	Normal range
Immunoglobulin G	1.53 g/L	(7–16)
Immunoglobulin A	59.3 g/L	(0.7–4)
Immunoglobulin M	0.186 g/L	(0.4–2.3)
Lambda free light chain	62.2 mg/dL	(8.3–27)
Kappa free light chain	9.29 mg/dL	(6.7–22.4)
Free kappa to free lambda ratio	0.15	(0.26–1.65)
Beta 2 microglobulin	5.33 mg/L	(0.97–2.64)

elevated numbers of CD38-positive abnormal plasma cells. In the bone marrow FISH analysis, 13q14.3 80% normal 20% number 13 chromosomal monosomy signals were observed, 25% CKS1B gene expression was increased. Also, p53 and Ig heavy chain (IgH)/breakapart were normal. Hence, the final diagnosis revealed IgA lambda free light chain MM. The patient was transferred to the hematology clinic and was treated with zoledronic acid (4 mg iv infusion) and one cycle of bortezomib plus cyclophosphamide plus dexamethasone (bortezomib 1.5 mg/m² subcutaneously on D1, 8, 15, 22, cyclophosphamide 300 mg/m² orally on D1, 8, 15, 22, dexamethasone 40 mg orally on D1, 18, 15, 22, repeated every 28 days) combination chemotherapy. In the follow-up, the patient experienced increased dyspnea and developed bilateral pleural effusion. The cytology sent from thoracentesis sampling was reported as plasmocyte rich material. The patient was admitted to the intensive care unit because of severe respiratory distress. The patient fell into a coma and died on the 3rd day of admission to an intensive care unit.

Discussion

SCLC is an aggressive form of lung cancer characterized by rapid doubling time and high growth rate and early metastasis development and is strongly associated with smoking. The most important prognostic factor in patients with SCLC is the extent of disease (stage) at presentation. Although SCLC is highly responsive to both chemotherapy and radiotherapy, it commonly relapses within months despite treatment. For patients with the limited-stage disease, limited to the ipsilateral hemithorax and regional lymph nodes, median survivals range from 15 to 20 months, and the reported five-year survival rate is 10 to 13 percent. Patients with the limited-stage disease are primarily treated with a combination of chemotherapy (cisplatin plus etoposide) and radiation therapy. SCLC has been rare in never smokers. Exposure to tobacco and multiple genetic defects including p53 mutations, loss of the retinoblas-

toma gene (RB1) function at 13q14, loss of PTEN, MYC amplification, activation of telomerase, and strong expression of cKit are related with oncogenesis in SCLC. However, mutations in the EGFR and KRAS oncogenes and p16 abnormalities are rare [3, 4].

MM is characterized by the neoplastic proliferation of plasma cells producing a monoclonal immunoglobulin. Older age, immunosuppression, environmental exposures such as radiation, benzene, and other organic solvents including herbicides, and insecticides, and some primary (IgH chain translocations, trisomies) and secondary cytogenetic abnormalities (secondary IgH translocations, deletion of 17p13 on p53 locus, Ras mutations, activation of NF kappa B) appear to play a major role in the development of MM [5, 6].

Careful monitoring for the development of SPM in patients with SCLC is necessary for long-term survivors, because the risk of developing SPM in these patients is significantly increased. The cessation of cigarette smoking after successful therapy is associated with a significantly decreased risk of an SPM [7]. The risk of SPM was increased by a number of chemotherapy cycles > 6, an age of > 60, treatment with combination chemotherapy, and chest irradiation [8, 9]. In a study including sixty-one patients who survived for more than two years, SPM was observed in seven patients (four with non-small cell lung cancer, two with gastric cancer, and one with prostate cancer) [10]. In another study including forty-seven patients who were identified to be free of disease at two years, SPM was observed in 14 patients. In these patients, aerodigestive tract malignancies associated with smoking as SPM has been developed [11]. Also, in previous studies, the development of hematologic malignancy as SPM in long-term survivors after treatment for SCLC has been reported. Hematologic malignancy developed in these patients was leukemia [12–15]. However, MM development as SPM in patients with SCLC has never been reported. To the best of our knowledge, this is the first reported case in the literature. The patient stopped smoking during the treatment for SCLC, but had started again six months after the end of the treatment. From the literature and past experience, we were expecting smoking-induced SPM development, but we were surprised by the development of MM in our patient. Because MM is not a smoking-related malignancy. We think that increased predisposition to MM development may relate to secondary effects of multimodality treatment including chemotherapy and radiotherapy.

Conclusion

We presented the development of MM 5 years after treatment in a patient with SCLC who was treated for

one year and then followed up with stable findings. It should be kept in mind that a patient with SCLC who is a long-term survivor and presents with back pain may have developed a primary malignancy originating from bone marrow rather than a bone metastasis. Patients should be advised smoking cessation after the treatment and diagnosis of SCLC. Also, the patients with SCLC who are long-term survivors should be closely monitored for the development of SPM.

Clinical practice points

Patients with long-term remission after being treated for small cell lung cancer must be close followed up for second primary cancers.

Acknowledgments

We thank the Department of Hematology for their contribution to the diagnosis of the patient.

Conflict of interest

The authors have declared no conflicts of interest.

References

- Manapov F, Käsmann L, Roengvoraphoj O, et al. Prophylactic cranial irradiation in small-cell lung cancer: update on patient selection, efficacy and outcomes. *Lung Cancer (Auckl)*. 2018; 9: 49–55, doi: [10.2147/LCTT.S137577](https://doi.org/10.2147/LCTT.S137577), indexed in Pubmed: [30323698](https://pubmed.ncbi.nlm.nih.gov/30323698/).
- Rajkumar S, Dimopoulos M, Palumbo A, et al. International Myeloma Working Group updated criteria for the diagnosis of multiple myeloma. *The Lancet Oncol*. 2014; 15(12): e538–e548, doi: [10.1016/s1470-2045\(14\)70442-5](https://doi.org/10.1016/s1470-2045(14)70442-5).
- Wistuba II, Gazdar AF, Minna JD. Molecular genetics of small cell lung carcinoma. *Semin Oncol*. 2001; 28(2 Suppl 4): 3–13, indexed in Pubmed: [11479891](https://pubmed.ncbi.nlm.nih.gov/11479891/).
- Hosoya Y, Gemma A, Seike M, et al. Alteration of the PTEN/MMAC1 gene locus in primary lung cancer with distant metastasis. *Lung Cancer*. 1999; 25(2): 87–93, doi: [10.1016/s0169-5002\(99\)00052-5](https://doi.org/10.1016/s0169-5002(99)00052-5), indexed in Pubmed: [10470842](https://pubmed.ncbi.nlm.nih.gov/10470842/).
- Riedel DA, Pottern LM. The epidemiology of multiple myeloma. *Hematol Oncol Clin North Am*. 1992; 6(2): 225–247, indexed in Pubmed: [1582971](https://pubmed.ncbi.nlm.nih.gov/1582971/).
- López-Corral L, Gutiérrez NC, Vidriales MB, et al. The progression from MGUS to smoldering myeloma and eventually to multiple myeloma involves a clonal expansion of genetically abnormal plasma cells. *Clin Cancer Res*. 2011; 17(7): 1692–1700, doi: [10.1158/1078-0432.CCR-10-1066](https://doi.org/10.1158/1078-0432.CCR-10-1066), indexed in Pubmed: [21325290](https://pubmed.ncbi.nlm.nih.gov/21325290/).
- Kawahara M, Ushijima S, Kamimori T, et al. Second primary tumours in more than 2-year disease-free survivors of small-cell lung cancer in Japan: the role of smoking cessation. *Br J Cancer*. 1998; 78(3): 409–412, doi: [10.1038/bjc.1998.507](https://doi.org/10.1038/bjc.1998.507), indexed in Pubmed: [9703291](https://pubmed.ncbi.nlm.nih.gov/9703291/).
- Jacoulet P, Depierre A, Moro D, et al. Long-term survivors of small-cell lung cancer (SCLC): a French multicenter study. *Groupe d'Oncologie de Langue Française. Ann Oncol*. 1997; 8(10): 1009–1014, doi: [10.1023/a:1008287922285](https://doi.org/10.1023/a:1008287922285), indexed in Pubmed: [9402175](https://pubmed.ncbi.nlm.nih.gov/9402175/).
- Tucker MA, Murray N, Shaw EG, et al. Second primary cancers related to smoking and treatment of small-cell lung cancer. *Lung Cancer Working Cadre. J Natl Cancer Inst*. 1997; 89(23): 1782–1788, doi: [10.1093/jnci/89.23.1782](https://doi.org/10.1093/jnci/89.23.1782), indexed in Pubmed: [9392619](https://pubmed.ncbi.nlm.nih.gov/9392619/).
- Yoshida T, Matsui K, Masuda N, et al. [Risk of second primary cancer in two-year survivors of small cell lung cancer]. *Nihon Kyobu Shikkan Gakkai Zasshi*. 1996; 34(7): 741–746, indexed in Pubmed: [8810753](https://pubmed.ncbi.nlm.nih.gov/8810753/).
- Heyne KH, Lippman SM, Lee JJ, et al. The incidence of second primary tumors in long-term survivors of small-cell lung cancer. *J Clin Oncol*. 1992; 10(10): 1519–1524, doi: [10.1200/JCO.1992.10.10.1519](https://doi.org/10.1200/JCO.1992.10.10.1519), indexed in Pubmed: [1328547](https://pubmed.ncbi.nlm.nih.gov/1328547/).
- Lassen U, Osterlind K, Hansen M, et al. Radiotherapy of small cell lung cancer. An analysis with special reference to autopsy findings. *Prog Clin Biol Res*. 1985; 201(5): 141–152, indexed in Pubmed: [3006081](https://pubmed.ncbi.nlm.nih.gov/3006081/).
- Sagman U, Lishner M, Maki E, et al. Second primary malignancies following diagnosis of small-cell lung cancer. *J Clin Oncol*. 1992; 10(10): 1525–1533, doi: [10.1200/JCO.1992.10.10.1525](https://doi.org/10.1200/JCO.1992.10.10.1525), indexed in Pubmed: [1328548](https://pubmed.ncbi.nlm.nih.gov/1328548/).
- Johnson DH, Porter LL, List AF, et al. Acute nonlymphocytic leukemia after treatment of small cell lung cancer. *Am J Med*. 1986; 81(6): 962–968, doi: [10.1016/0002-9343\(86\)90388-8](https://doi.org/10.1016/0002-9343(86)90388-8), indexed in Pubmed: [3026177](https://pubmed.ncbi.nlm.nih.gov/3026177/).
- Kono M, Allen PK, Lin SH, et al. Incidence of Second Malignancy after Successful Treatment of Limited-Stage Small-Cell Lung Cancer and Its Effects on Survival. *J Thorac Oncol*. 2017; 12(11): 1696–1703, doi: [10.1016/j.jtho.2017.07.030](https://doi.org/10.1016/j.jtho.2017.07.030), indexed in Pubmed: [28804012](https://pubmed.ncbi.nlm.nih.gov/28804012/).