

Pictures in oncology

NOWOTWORY Journal of Oncology 2022, volume 72, number 5, 353 DOI: 10.5603/NJ0.a2022.0045 © Polskie Towarzystwo Onkologiczne ISSN 0029-540X, e-ISSN: 2300-2115 www.nowotwory.edu.p1

Dedifferentiated liposarcoma of the retroperitoneum presenting as an ossified lesion

Justyna Tuziak¹, Iwona Kalinowska², Anna Szumera-Ciećkiewicz¹

¹Pathology Department, Maria Sklodowska-Curie National Research Institute of Oncology, Warsaw, Poland ²Department of Soft Tissue/Bone Sarcoma and Melanoma, Maria Sklodowska-Curie National Research Institute of Oncology, Warsaw, Poland

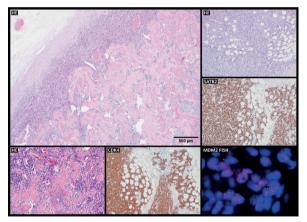

HE – hematoxylin & eosin

Figure. 1. DDLS with osteosarcomatous differentiation

Dedifferentiated liposarcoma (DDLS) develops in patients with atypical lipomatous tumors / well-differentiated liposarcomas. It may be present in the first resection but more often develops when well-differentiated liposarcoma recurs. The most frequent localization is retroperitoneum. In advanced disease, a well-differentiated component may be obscured and difficult to find. The dedifferentiated part most frequently consists of high-grade sarcoma of no special type [1]. Occasionally malignant heterogeneous elements with chondroid, osteoid, or rhabdoid differentiation may be present.

Here we report a rare case of a 72-year-old male patient who presented with an abdominal mass. He underwent a ri-

ght hemicolectomy and right nephrectomy. On gross examination, the tumor measuring 21 x 17 x 10 cm demonstrated a lipomatous component and an abundant non-lipomatous component with extensive osseous areas, requiring decalcification. Microscopically, a well-differentiated liposarcoma with an abrupt transition to a high-grade sarcoma was present. Within the osseous component, osteosarcomatous areas with obvious osteoid and atypical lamellar bone formation were found (fig. 1). The MDM2 and CDK4 expression by immunohistochemistry and fluorescence in situ hybridization (FISH) are supporting tools used in pathological differential diagnosis; a positive reaction with SATB2 is characteristic of osteosarcomatous differentiation. DDLS represent an aggressive variant of liposarcomas. The sarcomatous component dictates the outcome and biological behavior. DDLS recurs locally and shows distant metastases in 40-83% and 15-30% of all cases. The findings of atypical heterogenous components is crucial as it drives the prognosis.

In conclusion, the "osteosarcoma" – resembling DDLS is a rare phenomenon [2]. The radiological image may be confusing, so we emphasize that careful sampling of the whole lesion accompanied by pathological and molecular examination is needed for correct diagnosis.

References

- Fletcher CDM, Bridge JA, Hogendoorn P, Mertens FW. WHO classification of tumours editorial board: soft tissue and bone tumours. 5th ed. IARC, Lyon 2020.
- Fujii T, Arai T, Sakon M, et al. Retroperitoneal dedifferentiated liposarcoma with osteosarcomatous components: a case report. Int J Clin Exp Pathol. 2013; 6(7): 1427–1431, indexed in Pubmed: 23826426.

How to cite:

Tuziak J, Kalinowska I, Szumera-Ciećkiewicz A. Dedifferentiated liposarcoma of the retroperitoneum presenting as an ossified lesion. NOWOTWORY J Oncol 2022; 72: 353.

This article is available in open access under Creative Common Attribution-Non-Commercial-No Derivatives 4.0 International (CC BY-NC-ND 4.0) license, allowing to download articles and share them with others as long as they credit the authors and the publisher, but without permission to change them in any way or use them commercially.