Available online at [www.sciencedirect.com](http://www.sciencedirect.com)

ScienceDirect

journal homepage: <http://www.elsevier.com/locate/pjnns>

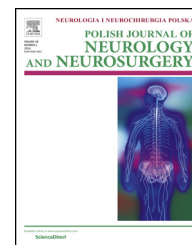

## Letter to Editor

# Posterior reversible encephalopathy syndrome in immunoglobulin A-associated vasculitis

### Keywords:

Hypertension  
 Posterior leukoencephalopathy syndrome  
 Purpura  
 Schönlein-Henoch

### Authors' Contributions

All authors equally contributed to the preparation of this letter.

### REFERENCES

Arslan et al. [1] recently reported the well-documented case of a 14-year-old male patient affected by immunoglobulin A-associated vasculitis (formerly known as Henoch-Schönlein syndrome) with moderate hypertension, whose course was complicated by posterior reversible encephalopathy syndrome. The authors identified no more than seven further published cases of posterior reversible encephalopathy syndrome complicating immunoglobulin A vasculitis [1].

We performed a detailed review of the literature [2–7] and found a total of 23 rather well-documented cases (11 females and 12 males) published between 1990 and 2017. Patients' age ranged from 5 to 38 years (median age 8 years; 2 patients aged  $\geq 19$  years). Blood pressure was normal or moderately elevated in 13 (57%) and severely elevated in the remaining 10 (43%) cases, pointing out that, in immunoglobulin A vasculitis, posterior reversible encephalopathy syndrome may result from cerebral vasculitis, from severe rapid increase in blood pressure or from both.

### Conflict of interest

All authors have no conflict of interest to report.

### Funding

None to declare.

- [1] Arslan H, Yavuz A, Arslan A, Aycan A. Posterior reversible encephalopathy syndrome in IgA vasculitis: neuroimaging of a 14-year-old child. *Neurol Neurochir Pol* 2018;52(1):107–11.
- [2] Lava SAG, Peeters GG, Bianchetti MG, Goeggel Simonetti B, Simonetti GD, Milani GP. Posterior reversible encephalopathy syndrome in Henoch-Schönlein purpura. *Rheumatol Int* 2017;37(3):461–3.
- [3] Singh Urias D, Zaltzman S, Gómez Garza G, Murata C. Encefalopatía posterior reversible. Experiencia en el Instituto Nacional de Pediatría. *Rev Cienc Clín* 2014;15(1):14–21.
- [4] Dos Santos D, Langer FW, Dos Santos T, Rafael Tronco Alves G, Feiten M, Teixeira de Paula Neto W. Posterior reversible encephalopathy syndrome as a complication of Henoch-Schönlein purpura in a seven-year-old girl. *Scott Med J* 2017;62(1):34–7.
- [5] Pacheva IH, Ivanov IS, Stefanova K, Chepicheva E, Chochkova L, Grozeva D, et al. Central nervous system involvement in Henoch-Schönlein purpura in children and adolescents. *Case Rep Pediatr* 2017;2017:5483543.
- [6] Shen H, Mao J, Shu Q, Du L. Encephalopathy in Henoch-Schönlein purpura. *Indian Pediatr* 2017;54(8):675–7.
- [7] Emeksiz S, Kutlu NO, Çaksen H, Alkan G, Yıkmaç HŞ, Tokgöz H. Posterior reversible encephalopathy syndrome in children: a case series. *Turk Pediatri Ars* 2016;51(4):217–20.

Gregorio P. Milani<sup>a</sup>

Mario G. Bianchetti<sup>b,\*</sup>

Sebastiano A.G. Lava<sup>c</sup>

<sup>a</sup>Foundation IRCCS Ca' Granda, Ospedale Maggiore Policlinico, University of Milan, Pediatric Emergency Department, Milan, Italy

<sup>b</sup>Università della Svizzera Italiana, Lugano, Switzerland

<sup>c</sup>University Children's Hospital, Inselspital, and University of Bern, Bern, Switzerland

---

\*Corresponding author  
E-mail address: [mario.bianchetti@usi.ch](mailto:mario.bianchetti@usi.ch) (M.G. Bianchetti)

<https://doi.org/10.1016/j.pjnns.2018.08.009>

0028-3843/

© 2018 Polish Neurological Society. Published by Elsevier Sp. z  
o.o. All rights reserved.

Received 13 August 2018  
Accepted 24 August 2018  
Available online 5 September 2018