## Supplementary File



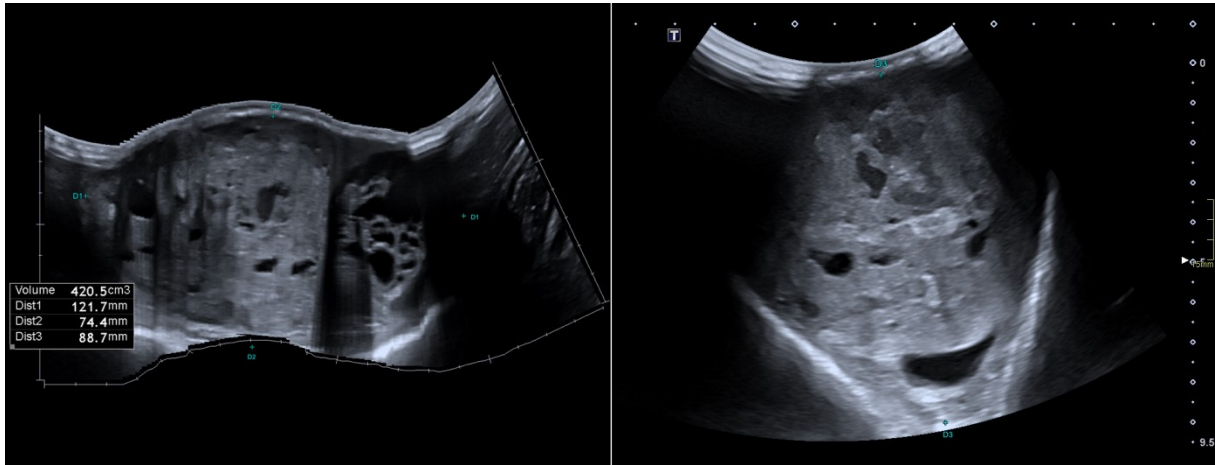

**Figure S1-2.** Testicular ultrasound, left testicular tumor (121.7 x 74.4 x 88.7 mm, volume 420.5cm<sup>3</sup>).



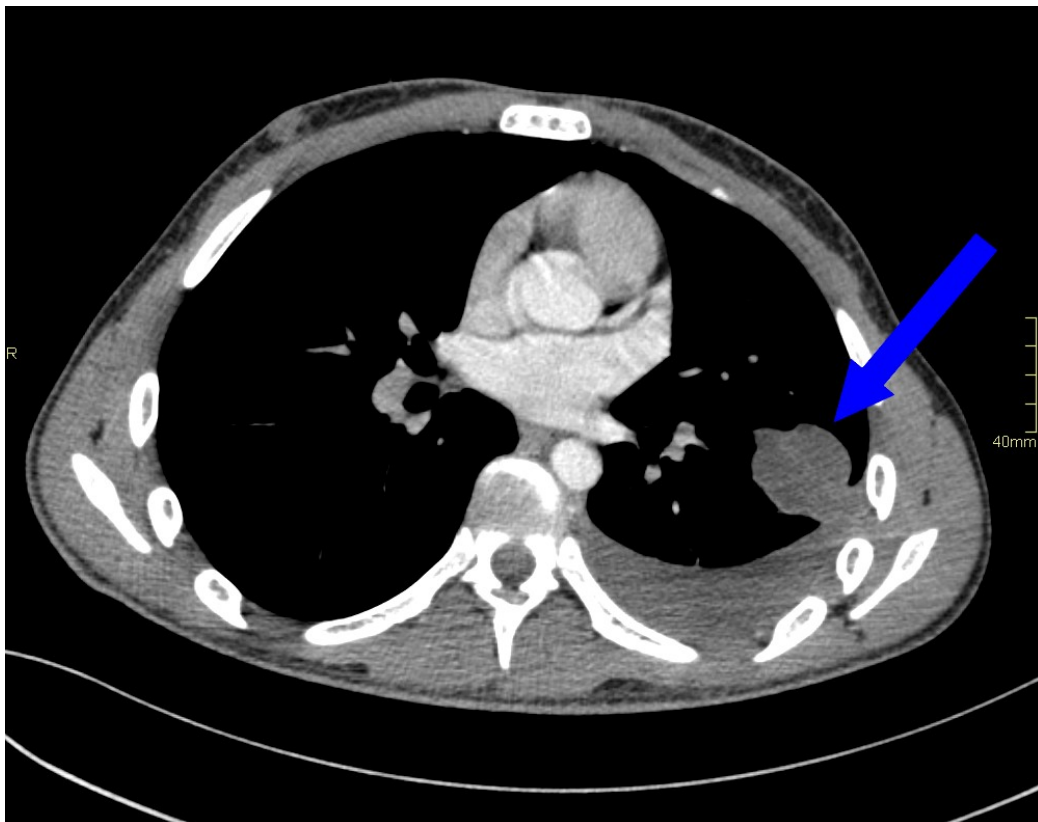

**Figure S3.** A follow-up CT performed 4 weeks after starting chemotherapy, reduction of atelectasis with persistent fluid in the left pleural cavity and metastasis in the left lung (blue arrow)