Supplementary material

Kleczyński P, Zajdel W, Niewiara Ł, et al. Combined orbital atherectomy and intracoronary lithotripsy assisted by mechanical circulatory support in a patient with NSTEMI and last remaining vessel. Kardiol Pol. 2022.

Please note that the journal is not responsible for the scientific accuracy or functionality of any supplementary material submitted by the authors. Any queries (except missing content) should be directed to the corresponding author of the article.

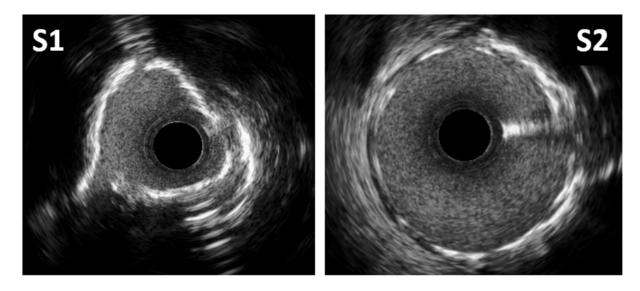

Figure S1. Baseline high-definition intravascular ultrasound in medial portion of the left anterior descending artery with 360° calcifications

Figure S2. Final high-definition intravascular ultrasound with good stent apposition