Supplementary material

Shumkova M, Vassilev D, Karamfiloff K, et al. Acute myocartditisassociated with *Pfizer/BioNTech vaccine*. Kardiol Pol. 2021.

Please note that the journal is not responsible for the scientific accuracy or functionality of any supplementary material submitted by the authors. Any queries (except missing content) should be directed to the corresponding author of the article.

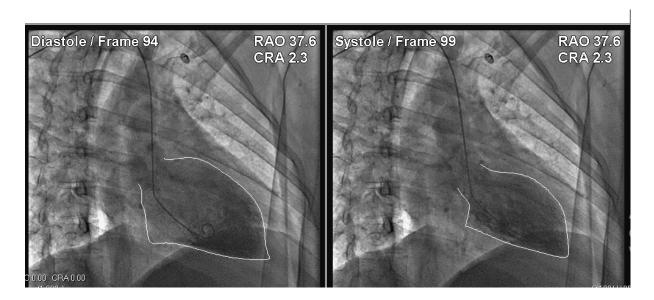

Figure S1. Left ventriculography: end-diastolic volume 199 ml, end-systolic volume 111 ml, Stroke volume 88 ml, ejection fraction — 44 % (Simpson's Method) with hypokinesis of mild and basal segments of the anterior and inferior wall