Milczanowski K, Tyczyński P, Dąbrowski M, et al. Hypertrophic obstructive cardiomyopathy and cor triatriatum sinistrum. A casuistic coexistence. Kardiol Pol. 2021.

Please note that the journal is not responsible for the scientific accuracy or functionality of any supplementary material submitted by the authors. Any queries (except missing content) should be directed to the corresponding author of the article.

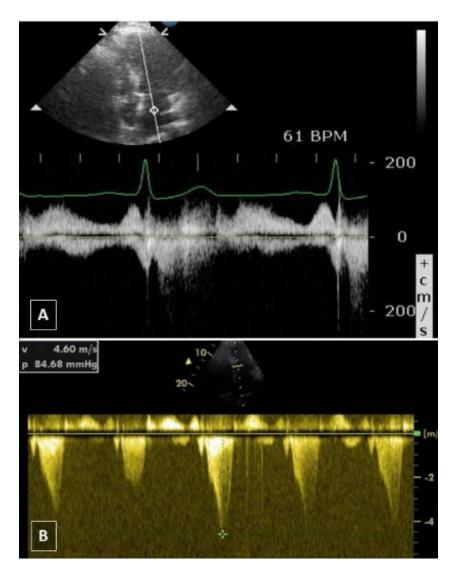

Figure S1.Transthoracic echocardiography. **A.** Non-significant gradient across the membrane within the left atrium, as measured by pulse wave Doppler. **B.** Dynamic gradient across the left ventricle outflow tract up to 80 mm Hg, as assessed by continuous wave Doppler