## Supplementary material

Tyczyński P, Woźniak O, Michałowska I, et al. Scimitar syndrome and a common origin of the brachiocephalic trunk and left common carotid artery: a unique coexistence. Kardiol Pol. 2021; 79: 358-359. doi:10.33963/KP.15818

Please note that the journal is not responsible for the scientific accuracy or functionality of any supplementary material submitted by the authors. Any queries (except missing content) should be directed to the corresponding author of the article.

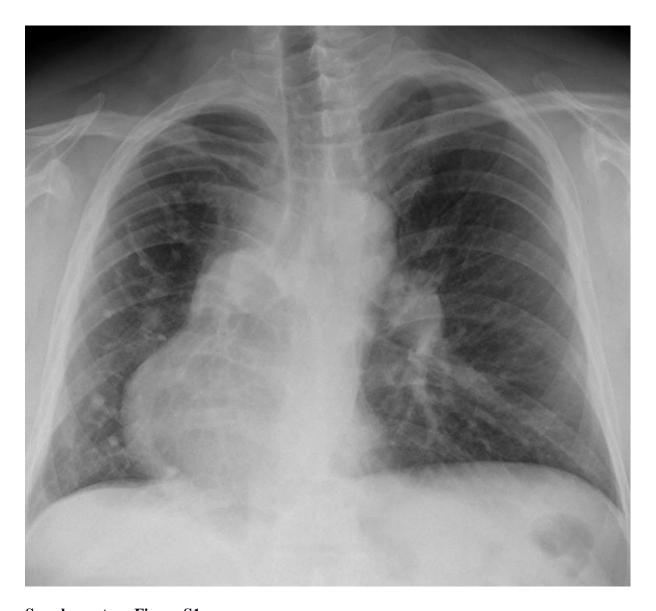

## **Supplementary Figure S1**

Chest X-ray. Dextrocardia with the right ventricle dominance. Enlarged pulmonary trunk

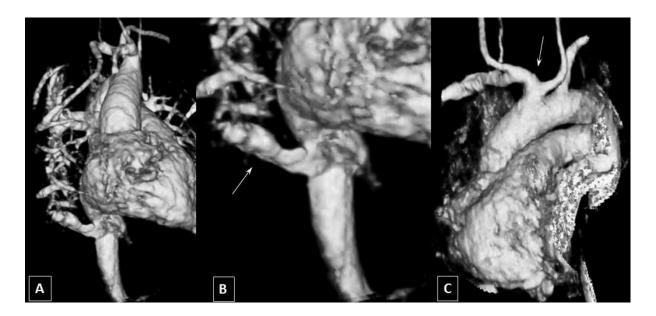

**Supplementary Figure S2** 

Cardiac magnetic resonance. A) Large abnormal vessel draining from the right pulmonary veins to the vena cava inferior. B) Enlargement of the image "A" - arrow indicates the cited above vessel. C) Common origin of the innominate and carotid arteries (white arrow).