Lewandowski M, Syska P, Kowalik I. Children and young adults treated with transvenous and subcutaneous implantable cardioverter-defibrillators: a 22-year single-center experience and new perspectives. Kardiol Pol. 2020; 78: 869-874. doi:10.33963/KP.15469

Please note that the journal is not responsible for the scientific accuracy or functionality of any supplementary material submitted by the authors. Any queries (except missing content) should be directed to the corresponding author of the article.

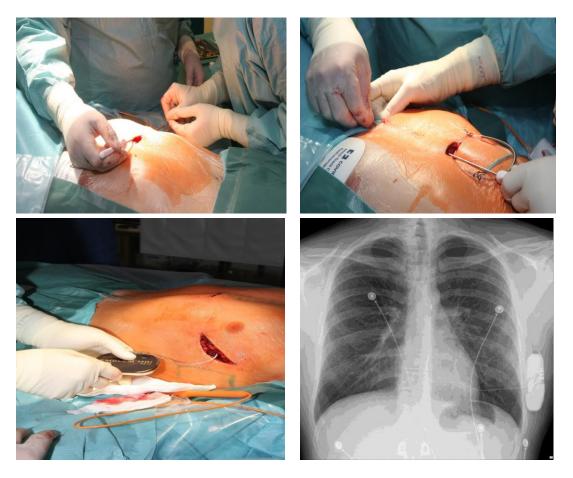

Figure S1. Subcutaneous implantable cardioverter defibrillator (S-ICD) - implantation technique. Upper panels: horizontal and vertical lead tunneling with a tunneling tool. Lower left: intermuscular pocket formation (between the serratus anterior and lattissimus dorsi muscles). Lower right: post-implant chest X–ray, typical position of pulse generator and parasternal lead position.

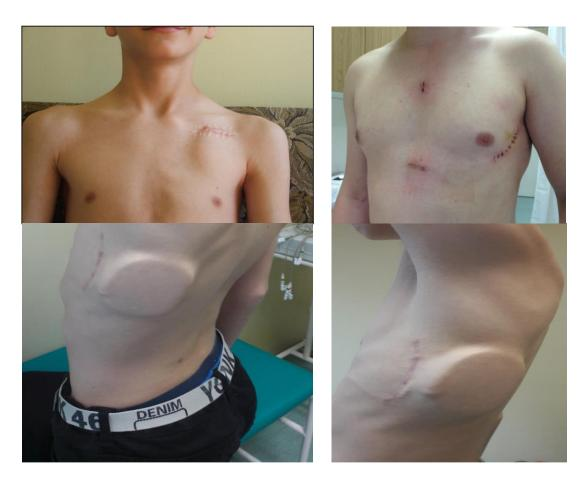

Figure S2. Typical chest pulse generator position. Upper panels, left: transvenous implantable cardioverter defibrillator (T-ICD) in a 12-year-old boy, right: Subcutaneous implantable cardioverter defibrillator (S-ICD) in a 19-year-old male. Lower panels, left and right: S-ICD in a 15-year-old boy (body mass index, 15.6 kg/m²). All patients or their legal representatives provided written informed consent for photo publication.