Effective percutaneous coronary intervention against compression by primitive mediastinal myxoid liposarcoma

Fortunato Iacovelli^{1,2}, Federica Mazzone¹, Nicola Signore³, Pierfrancesco D'Ambrosio^{4,5}, Angela Gaudiano⁶, Laura Piscitelli¹, Leonarda Maurmo^{7,8}, Riccardo Memeo¹, Carlo D'Agostino³

Correspondence to:

Fortunato lacovelli, MD, PhD, Division of University Cardiology, Cardiothoracic Department, Policlinico University Hospital, Piazza Giulio Cesare 11, 70124 Bari, Italy, phone: +39 32 009 316 65; e-mail:

fortunato.iacovelli@gmail.com Copyright by the Author(s), 2022 DOI: 10.33963/KP.a2022.0153

Received:

April 6, 2022

Accepted:

June 20, 2022

Early publication date: June 21, 2022 Despite its uncommon occurrence, coronary insufficiency could be also caused by extrinsic compression from surrounding anatomopathological structures, including malignancies: only a few cases of compression by primary mesenchymal tumors leading to acute myocardial infarction (MI) have been reported in the literature [1, 2]. Although it could be successfully treated with percutaneous coronary intervention (PCI), complete surgical resection is the only effective therapeutic option to improve prognosis.

In September 2021, a 71-year-old, hypertensive, and heavy smoking male patient was referred because of a subacute MI. An echocardiogram highlighted a moderately depressed (35%) left ventricular ejection fraction, with akinesis of the anterior and anterolateral mid-apical segments. Coronary angiography only showed total occlusion of the proximal left anterior descending (LAD) branch with poor collateral filling, in a left dominance setting (Figure 1A). A combined gated-positron emission tomography and myocardial scintigraphy showed the viability of an unperfused anterior wall and apex. Although it was not too late for revascularization, the patient declined an ad hoc PCI of LAD. Nevertheless, the same positron emission tomography also put in evidence an abnormal accumulation of ¹⁸F-fluorodeoxyglucose in the left atrium (Figure 1B). The subsequent computed tomography angiography detected an expansive solid lesion involving the anterior mediastinum, the LAD coronary artery, the left atrial appendage, the left superior pulmonary vein, and the lingula parenchyma (Figure 1C). As metastases at the subcarinal lymph nodes and adrenals were observed too, an adrenal needle biopsy was performed: the histological analysis showed a myxoid liposarcoma (Figure 1D). Given the revascularization refusal and pending the evaluation of the best oncological treatment, an automatic cardioverter-defibrillator for sudden death primary prevention was implanted. Soon afterward, the patient was discharged on dual antiplatelet therapy with acetylsalicylic acid and clopidogrel.

In November 2021, he was readmitted because of anterolateral ST-segment elevation MI complicated by pulmonary subedema. An echocardiogram demonstrated a further worsening of the left ventricular contractility. Once his clinical condition ameliorated, coronary angiography documented a slight improvement in collateralization of the occluded LAD. A significant stenosis of the proximal left circumflex branch (Figure 1E) was effectively treated with direct implantation of a single, durable polymer, everolimus-eluting stent 3.5×23 mm (Figure 1F). After another computed tomography showing a further increase in myxoid liposarcoma dimension, the patient was finally discharged with an indication for chemotherapy with eribulin: he

¹Division of University Cardiology, Cardiothoracic Department, Policlinico University Hospital, Bari, Italy

²Division of Cardiology, "SS. Annunziata" Hospital, Taranto, Italy

³Division of Hospital Cardiology, Cardiothoracic Department, Policlinico University Hospital, Bari, Italy

⁴Section of Diagnostic Imaging, Interdisciplinary Department of Medicine, University of Bari "Aldo Moro", Bari, Italy

⁵Division of Radiology, "SS. Annunziata" Hospital, Taranto, Italy

Division of University Nuclear Medicine, Department of Diagnostic Pathology, Bioimaging and Public Health, Policlinico University Hospital, Bari, Italy

⁷Molecular Diagnostics and Pharmacogenetics Service, Department of Services, "Giovanni Paolo II" Oncological Research Hospital, Bari, Italy

⁸Department of Pharmacy, Pharmaceutical Sciences, University of Bari "Aldo Moro", Bari, Italy

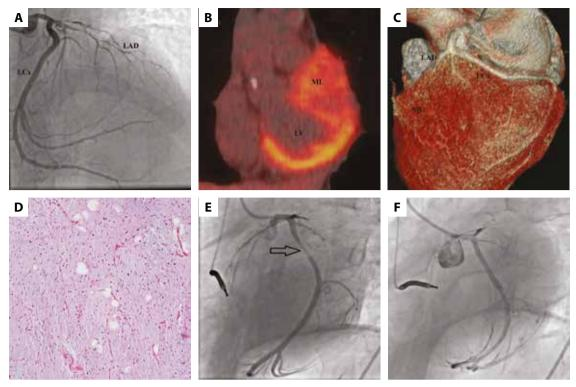

Figure 1. Transradial invasive coronary angiography showing left coronary dominance, with total occlusion of the LAD and absence of stenosis of the LCx (**A**). Coronal (**B**) fused positron emission/computed tomography images demonstrating an intensely ¹⁸F-fluorodeoxy-glucose avid mass (maximal standardized uptake value 13.1) on the left atrium. 3D volume-rendered computed tomography angiography showing neoplastic compression of the LAD branch in the oblique-axial plane (**C**). Histopathological evaluation showing ML characterized by signet-ring type lipoblasts, usually determining a low potential for metastasis (**D**). Transfemoral coronary angiography showing significant stenosis (the arrow) of the proximal LCx (**E**), followed by percutaneous coronary intervention with implantation of a XIENCE Sierra[™] stent (Abbott Cardiovascular, Nathan Lane North Plymouth, MN, US) (**F**)

Abbreviations: LAD, left anterior descending; LCx, left circumflex; LV, left ventricle; ML, myxoid liposarcoma

did not worsen his cardiological symptoms at subsequent clinical follow-up.

Liposarcomas are the second most common type of soft tissue sarcomas. Primary mediastinal liposarcomas represent <1% of all mediastinal tumors, just as myxoid subtypes of mediastinal liposarcomas are the rarest in this category [3]. Myxoid liposarcoma mostly has expansive growth, thus it tends to give more easily late-onset compression symptoms compared to other mesenchymal malignancies, which results in poor prognosis [4].

Primitive myxoid liposarcoma has never been responsible for coronary compression till now. Just a single case of non-ST-segment elevation MI by metastatic myxoid liposarcoma effectively treated with palliative implantation of two bare metal stents has been reported [5]. Conversely, despite the absence of a consensus on management of neoplastic extrinsic compression, a PCI with drug-eluting stent deployment has already turned out to be effective against other primitive malignancies.

Article information

Conflict of interest: None declared. **Funding:** None.

Open access: This article is available in open access under Creative Common Attribution-Non-Commercial-No Derivatives 4.0 International (CC BY-NC-ND 4.0) license, allowing to download articles and share them with others as long as they credit the authors and the publisher, but without permission to change them in any way or use them commercially. For commercial use, please contact the journal office at kardiologiapolska@ptkardio.pl.

REFERENCES

- Atri DS, Tsao AL, Yu PB, et al. ST-segment elevation myocardial infarction due to right coronary artery compression by cardiac synovial sarcoma. JACC Cardiovasc Interv. 2019; 12(17): e145–e147, doi: 10.1016/j. jcin.2019.05.045, indexed in Pubmed: 31422086.
- Kaur NJ, Piranavan P, Thabet R, et al. Large pericardial angiosarcoma encasing the ostial right coronary artery requiring percutaneous coronary intervention. JACC Cardiovasc Interv. 2019; 12(17): e149–e153, doi: 10.1016/j.jcin.2019.06.002, indexed in Pubmed: 31422089.
- Hahn HP, Fletcher CDM. Primary mediastinal liposarcoma: clinicopathologic analysis of 24 cases. Am J Surg Pathol. 2007; 31(12): 1868–1874, doi: 10.1097/PAS.0b013e318093f925, indexed in Pubmed: 18043041.
- Burazor I, Aviel-Ronen S, Imazio M, et al. Primary malignancies of the heart and pericardium. Clin Cardiol. 2014; 37(9): 582–588, doi: 10.1002/clc.22295, indexed in Pubmed: 24895291.
- Cuisset T, Fernandez C, Jolibert M, et al. Acute coronary syndrome due to extrinsic compression of the left coronary system by metastatic liposarcoma successful treatment with percutaneous coronary intervention. J Am Coll Cardiol. 2011; 58(19): 2014, doi: 10.1016/j.jacc.2010.12.054, indexed in Pubmed: 22032716.