# Severe cardiovascular involvement in a patient with rheumatoid arthritis

Damla Yalcinkaya<sup>1</sup>, Mikail Yarlioglues<sup>1</sup>, Elif Ergun<sup>2</sup>, Ibrahim Etem Celik<sup>1</sup>, Fatih Oksuz<sup>1</sup>, Gokhan Cicek<sup>1</sup>, Mustafa Duran<sup>1</sup>, Sani Namik Murat<sup>1</sup>

<sup>1</sup>Department of Cardiology, Ankara Education and Research Hospital, Ankara, Turkey <sup>2</sup>Department of Radiology, Ankara Education and Research Hospital, Ankara, Turkey

### Correspondence to:

Assoc. Prof. Mikail Yarlioglues, MD, Department of Cardiology, Ankara Education and Research Hospital, Altindag, 06340 Ankara, Turkey, phone: +90 5454766320, e-mail: drmikailyar@gmail.com Copyright by the Author(s), 2021 Kardiol Pol. 2021; 79 (5): 577–578; DOI: 10.33963/KP.15879

Received: February 22, 2021

Revision accepted: March 2, 2021 Published online:

March 16, 2021

A 57-year-old female patient was admitted to the emergency department with angina pectoris. Her past medical history included hypertension and rheumatoid arthritis (RA). Electrocardiography revealed diffuse ST seqment depression. She was hospitalized with a diagnosis of the acute coronary syndrome. Diffuse aortic calcification was detected on posteroanterior and lateral chest radiography (Figure 1A and 1B). Echocardiography revealed severe aortic regurgitation and aortic root calcification (Supplementary material, Figure S1A and S1B). In addition, moderate mitral regurgitation and mitral annular calcification were observed (Supplementary material, Figure S1C and S1D). The left ventricular ejection fraction was normal. Coronary angiography revealed calcification of the left main coronary artery without evident obstructive coronary artery disease (Supplementary material, Figure S1E). We investigated the patient for widespread calcification of major vessels and viscera. Pathologic parenchymal punctate calcifications and nodular choroid plexus calcification were observed in the cerebrum on computed tomography (CT) images (Supplementary material, Figure S1F). Carotid artery Doppler ultrasound demonstrated atherosclerotic plaques in the left carotid artery and complete occlusion of the right carotid artery. Diffuse atheromatous plaques were detected in the aorta on sagittal and axial plane conventional thoracic CT images (Figure 1C and 1D) and three-dimensional reconstruction thoracic CT images, indicating porcelain aorta (PA) (Figure 1E). It was observed that episodes of bradycardia and tachycardia, detected by bedside monitoring, resulted in severe dyspnea and chest discomfort. She was symptom free other than these attacks during hospitalization. Severe bradycardia led to frequent premature ventricular contractions with long compensatory pauses. Twenty-four hour Holter monitoring recordings were compatible with sick sinus syndrome.

The underlying pathogenesis of cardiovascular disease in RA involves diffuse subclinical atherosclerosis and atherosclerotic plaque calcification caused by chronic inflammation [1]. The extent of systemic inflammation is a predictor of poor cardiovascular outcomes [2]. Aorta is the one of the main target tissue in most of autoimmune diseases [3]. Patients with RA have a higher risk of developing calcification in the aorta, and carotid and coronary arteries [4]. PA is detected incidentally on chest radiography or CT images as extensive calcification of the aorta. It is associated with increased morbidity and mortality. The atherosclerotic PA is associated with RA and seen in individuals with hypertension, hyperlipidemia, and other autoimmune diseases [5]. Chronic inflammatory response leads to immunological vascular damage, which triggers microinfarctions and contributes to dystrophic calcification of soft tissues.

We diagnosed valvular heart disease as mitral and aortic valve regurgitation, cardiac conduction disorder as sick sinus syndrome, and diffuse arterial calcification as PA in our patient. We detected the complete occlusion of the right carotid artery, and dystrophic cerebral and cardiac calcifications. We attributed severe dyspnea, and chest discomfort attacks to increased aortic insufficiency during bradycardia episodes and increased mitral insufficiency to tachycardia episodes. We implanted a dual-chamber pacemaker in the patient to prevent bradycardia episodes. To prevent tachycardia attacks, we administered the maximum well-tolerated dose of a beta-blocker to the patient, which resulted in evident clinical improvement in 1 week.

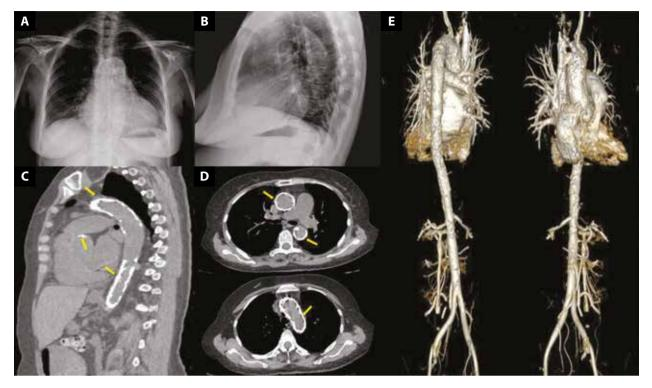

Figure 1. A, B. Chest radiography demonstrating diffuse aortic calcification. C, D. Conventional thoracic computed tomography images demonstrating diffuse aortic calcification. E. Three-dimensional reconstruction computed tomography images of the porcelain aorta

In conclusion, advanced cardiovascular and cerebral investigations should be performed during the clinical evaluation of patients with RA.

# Supplementary material

Supplementary material is available at https://journals. viamedica.pl/kardiologia\_polska.

## Article information

# Conflict of interest: None declared.

**Open access:** This article is available in open access under Creative Common Attribution-Non-Commercial-No Derivatives 4.0 International (CC BY-NC-ND 4.0) license, allowing to download articles and share them with others as long as they credit the authors and the publisher, but without permission to change them in any way or use them commercially. For commercial use, please contact the journal office at kardiologiapolska@ptkardio.pl.

How to cite: Yalcinkaya D, Yarlioglues M, Ergun E, et al. Severe cardiovascular involvement in a patient with rheumatoid arthritis. Kardiol Pol. 2021; 79(5): 577–578, doi: 10.33963/KP.15879.

### REFERENCES

- Cieśla M, Kolarz B, Majdan M, et al. IRF5 promoter methylation as a new potential marker of rheumatoid arthritis. Pol Arch Intern Med. 2019; 129(6): 370–376, doi: 10.20452/pamw.14863, indexed in Pubmed: 31169264.
- DeMizio DJ, Geraldino-Pardilla LB. Autoimmunity and inflammation link to cardiovascular disease risk in rheumatoid arthritis. Rheumatol Ther. 2020; 7(1): 19–33, doi: 10.1007/s40744-019-00189-0, indexed in Pubmed: 31853784.
- Bartczak-Rutkowska A, Trojnarska O, Ciepłucha A, et al. Enlarging aneurysm of the ascending aorta in a pregnant woman with Takayasu arteritis. Kardiol Pol. 2020; 78(1): 82–83, doi: 10.33963/KP.15059, indexed in Pubmed: 31724561.
- Paccou J, Brazier M, Mentaverri R, et al. Vascular calcification in rheumatoid arthritis: prevalence, pathophysiological aspects and potential targets. Atherosclerosis. 2012; 224(2): 283–290, doi: 10.1016/j.atherosclerosis.2012.04.008, indexed in Pubmed: 22703866.
- Abramowitz Y, Jilaihawi H, Chakravarty T, et al. Porcelain aorta: a comprehensive review. Circulation. 2015; 131(9): 827–836, doi: 10.1161/CIRCU-LATIONAHA.114.011867, indexed in Pubmed: 25737502.