

Ebstein's anomaly treated surgically in an adult female

Anomalia Ebsteina leczona operacyjnie u dorosłej pacjentki

Andrzej Gackowski^{1,2}, Magdalena Maria Frączek-Jucha¹, Radosław Rychlak¹, Patrick Perier³,
Jacek Pająk⁴, Szymon Pawlak⁵, Jadwiga Nessler¹

¹Department of Coronary Disease and Heart Failure, Jagiellonian University Medical College, John Paul II Hospital, Krakow, Poland

²Noninvasive Cardiovascular Laboratory, John Paul II Hospital, Krakow, Poland

³Cardiovascular Centre, Bad Neustadt/Saale, Germany

⁴Department of Pediatric Cardiology, School of Medicine in Katowice, Poland

⁵Department of Cardiac Surgery and Transplantology in Zabrze, Silesian Medical University, Poland

Abstract

A 21-year-old woman with Ebstein's anomaly was admitted with syncope on exertion, fatigue and dyspnea (NYHA III). Physical examination revealed systolic apical murmur. Echocardiography showed normal LVEF, apical displacement of the septal tricuspid leaflet, severe tricuspid regurgitation, right ventricle dilatation and dysfunction. After detailed evaluation, surgery of the right atrioventricular ostium was proposed. Five months after surgery the patient reported an improvement in exercise tolerance (NYHA II). Echocardiography showed mild residual tricuspid regurgitation.

Key words: Ebstein's anomaly, congenital heart diseases

Folia Cardiologica 2016; 11, 4: 348–350

Introduction

A 21-year-old woman with Ebstein's anomaly (EA) was admitted with syncope on exertion, fatigue and dyspnea (NYHA III). She was previously evaluated in several centers and considered inoperable.

Examination

Physical examination revealed systolic apical murmur. Resting ECG and Holter monitoring did not disclose abnormalities. Echocardiography showed normal LVEF. There was a 24 mm apical displacement of the septal tricuspid leaflet (STL) and right ventricle (RV) dilatation and dysfunction. The area of the atrialized portion of RV was 13 cm² and

the functional RV area 29 cm². The tricuspid valve annulus was severely dilated (53 mm) and a central 9 mm coaptation defect was a cause of severe tricuspid regurgitation (TR) – PISA 15 mm, VC 13 mm, ERO 1.04 cm². RVSP was 38 mm Hg (Fig. 1). A six-minute walk test revealed significant limitation of exercise capacity compared to a test done 4 years previously (210 vs. 450 metres). Cardiopulmonary exercise tests showed decreased VO₂max – 13.9 ml/kg/min. Cardiac catheterization revealed a cardiac index of 2.56 L/min/m².

Surgery

After detailed evaluation, surgery of the right atrioventricular ostium was proposed. The procedure involved

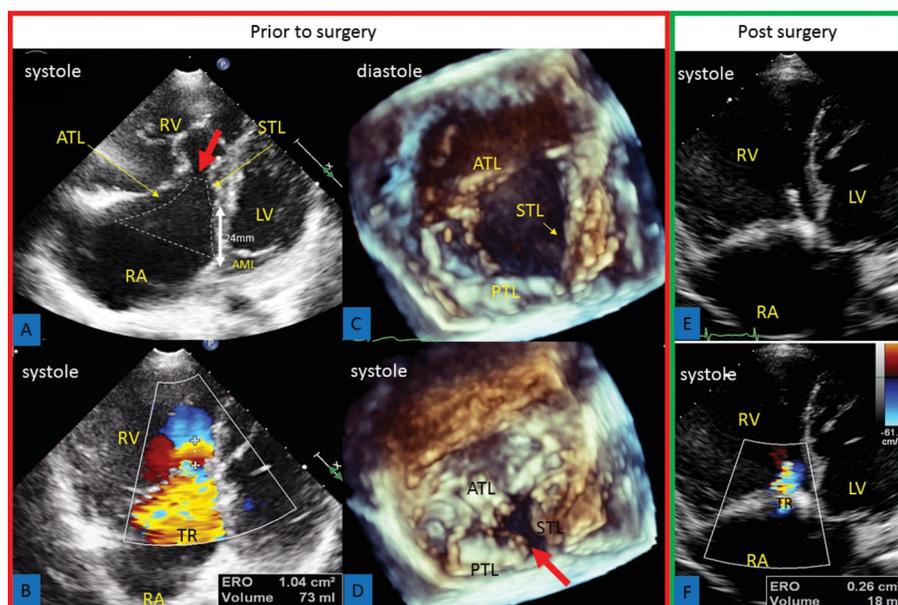

Figure 1A–F. Modified 4-chamber view (panels A and B). Typical for Ebstein's anomaly displacement of the septal tricuspid leaflet (STL), it is located at a distance of 24 mm from the anterior mitral leaflet (AML) – white arrow. The atrialized portion of the right ventricle is shown by the dashed line. The coaptation gap (red arrow) cause severe tricuspid regurgitation (TR) shown on panel B. Three-dimensional echocardiography (panels C and D) presenting diastolic and systolic views of the tricuspid valve confirm a large coaptation defect (red arrow) caused by pathology of the STL and annulus dilatation. Panels E and F show improved coaptation and a significant reduction in regurgitation after surgical plasty of the tricuspid valve. It was confirmed by significant reduction in the effective regurgitant orifice (ERO) and regurgitant volume; ATL – anterior tricuspid leaflet; RV – right ventricle; LV – left ventricle; RA – right atrium; PTL – posterior tricuspid leaflet

plication of the atrialized RV, liberation and plasty of tricuspid leaflets, and implantation of an artificial leaflet made of autologous pericardium, Gore-Tex chords, and an undersized Edwards Lifesciences Classic 34 mm ring. The perioperative period was complicated by RV failure treated with catecholamines.

Follow-up

Five months after surgery the patient reported an improvement in exercise tolerance (NYHA II). Echocardiography showed mild residual TR—PISA 4 mm, VC 3 mm, ERO 0.26 cm², RVSP 24 mm Hg (Fig. 1). RV dysfunction was present. A cardiopulmonary exercise test showed moderate improvement of VO₂max – 15.7 ml/kg/min.

Discussion

The morphology and clinical course of EA varies and depends on the severity of the TR, the degree of RV atrialization and both RV and LV function. Tricuspid valve repair was previously not very successful but outcomes are now promising thanks to new operating techniques and better preoperative evaluation, including 3D echocardiography. Indications for surgical repair include severe TR and NYHA class higher than II or arrhythmias or deteriorating exercise capacity

[1–3]. In selected EA cases, TV plasty and reduction of RV size is believed to be the best method of correction. The formation of a “cone” or double-leaflet valve is recommended to ensure normal function of the newly created TV [4–6]. The septal and/or posterior cusp of the tricuspid valve is absent in high-grade EA (in our patient), which makes the reconstruction of a double-leaflet valve impossible. In such cases, an artificial valve needs to be implanted. Patients with such valves require prolonged antithrombotic treatment and a repeat operation is frequently needed. In such patients the best alternative would be the Perier method of TV plasty, in which a TV cusp is created from the patient's pericardium and its free margin fixed with artificial chords.

Conclusions

This case proves improvement after surgery. The course was complicated due to RV dysfunction. It is possible that this could have been avoided if the patient was operated on at an earlier stage of disease. The case illustrates the difficulties in decision making and the correct timing of surgery in this patient group.

Conflict of interest

None declared.

Streszczenie

Pacjentka w wieku 21 lat z anomalią Ebsteina została przyjęta do szpitala z powodu zasłabnięć w trakcie wysiłku fizycznego, zmęczenia i duszności (III klasa wg NYHA). W badaniu przedmiotowym był obecny szmer skurczowy nad korniuszkiem serca. W badaniu echokardiograficznym stwierdzono: prawidłową frakcję wyrzutową lewej komory, przemieszczenie przegrodowego płotka zastawki trójdzielnej w głąb prawej komory, ciężką niedomykalność zastawki trójdzielnej, powiększenie i dysfunkcję prawej komory. Po wnikliwej ocenie klinicznej pacjentkę zakwalifikowano do plastyki zastawki trójdzielnej. Pięć miesięcy po operacji chora zgłaszała znaczną poprawę tolerancji wysiłku fizycznego (II klasa wg NYHA). W badaniu echokardiograficznym zobrazowano łagodną niedomykalność zastawki trójdzielnej.

Słowa kluczowe: anomalia Ebsteina, wady wrodzone serca

Folia Cardiologica 2016; 11, 4: 348–350

References

1. Baumgartner H., Bonhoeffer P., De Groot N.M. et al. ESC Guidelines for the management of grown-up congenital heart disease (new version 2010). *Eur. Heart J.* 2010; 31: 2915–2957.
2. Arya P., Beroukhim R. Ebstein anomaly: assessment, management, and timing of intervention. *Curr. Treat. Options Cardiovasc. Med.* 2014; 16: 338.
3. Booker O.J., Nanda N.C. Echocardiographic assessment of Ebstein's anomaly. *Echocardiography* 2015; 32 (Suppl 2): 69–80.
4. Da Silva J.P., Baumgratz J.F., Da Fonseca L. et al. The cone reconstruction of the tricuspid valve in Ebstein's anomaly. The operation: early and midterm results. *J. Thorac. Cardiovasc. Surg.* 2007; 133: 215–223.
5. Ibrahim M., Tsang V.T., Caruana M. et al. Cone reconstruction for Ebstein's anomaly: Patient outcomes, biventricular function, and cardiopulmonary exercise capacity. *J. Thorac. Cardiovasc. Surg.* 2015; 149: 1144–1150.
6. Dearani J.A., Mora B.N., Nelson T.J. et al. Ebstein anomaly review: what's now, what's next? *Expert Rev. Cardiovasc. Ther.* 2015; 13: 1101–1109.