Submitted: 28.07.2024
Accepted: 02.09.2024
Early publication date: 26.11.2024

Endokrynologia Polska
DOI: 10.5603/ep.101797
ISSN 0423–104X, e-ISSN 2299–8306

Pasireotide treatment in giant prolactinoma resistant to dopamine agonists

Maria Komisarz-Calik[1], *Grzegorz Zieliński*[2], *Karol Ciszek*[1], *Anna Bogusławska*[1], *Alicja Hubalewska-Dydejczyk*[1], *Aleksandra Gilis-Januszewska*[1]

[1]*Department of Endocrinology, Jagiellonian University Medical College, Cracow, Poland*
[2]*Department of Neurosurgery, Military Institute of Medicine, Warsaw, Poland*

Key words: *pasireotide; giant prolactinoma; prolactinoma; cabergoline*

Giant prolactinomas (GP), defined as tumours > 40 mm, are a scarce subtype of lactotroph plurihormonal pituitary neuroendocrine tumours (PitNET) (accounting for 2–3%), occurring predominantly in young men. Treatment of GP is often challenging and requires a multimodal approach [1]. Resistance to dopamine agonists (DA) is defined as a lack of normalisation of prolactin serum levels or lack of at least 30% reduction in maximum diameter of the tumour treated with standard dopamine agonist doses (7.5–10 mg/day of bromocriptine or 2.0 mg/week of cabergoline) for at least 6 months [2].

We present a case of a 17-year-old male with a DA-resistant GP treated with a second generation of somatostatin analogue-pasireotide LAR. In August 2022, the patient was admitted to the Endocrinology Department. He had been receiving cabergoline since 2020 and underwent 2 neurosurgical procedures in Ukraine (July 2020 and January 2021) due to severe headaches and vision disturbances. On admission, he complained of diplopia, temporal visual field deficits, persistent headaches (4/10 on the numerical rating scale [NRS]), presented with obesity, and symptoms of hypogonadism. Significantly elevated prolactin concentration [43.211 μIU/mL, reference range (RR): 86–324 μIU/mL], with decreased testosterone, low follicle-stimulating hormone (FSH), and luteinising hormone (LH) accompanied by thyroid-stimulating hormone (TSH) and free thyroxine (fT4) indicative of central hypothyroidism were detected. Magnetic resonance imaging (MRI) from July 2022 revealed a residual pituitary tumour (38 × 34 × 33 mm) infiltrating the right cavernous sinus and right optic nerve (Fig. 1AB). No heart valves abnormalities were found on echocardiography. The dose of cabergoline was increased to 3.5 mg/week. Levothyroxine (50 mcg/day) and testosterone injection (1×/2 weeks) were commenced. Due to high prolactin values (51,247 μIU/mL), cabergoline was uptritated to 4.5 mg/week. In May 2023, through the dopamine agonist resistance, a therapy with pasireotide LAR was implemented at the dose of 20 mg/month (increased to 40 mg/month after 6 months). After pasireotide commencement, the tumour dimensions stabilised (Fig. 1CD), and signs of tumour cystic degeneration occurred (Fig. 1EF). The patient reported remarkable headache alleviation (0/10 on the NRS scale), the appearance of facial hair, and body weight reduction. The ophthalmologic examination showed an improvement in the visual field. The prolactin level decreased to 35,000 μIU/mL (32% of the baseline concentration from September 2022).

Most GPs are benign; however, due to tumour dimensions, they might show aggressive behaviour, infiltrating the optic chiasm, sphenoid sinuses, or cavernous sinuses [1]. GPs usually respond well to DA therapy; cabergoline is the most effective DA [2]. Surgical treatment is indicated in pituitary apoplexy, cerebrospinal fluid leakage, and tumour growth despite optimal treatment. GPs are more often non-resectable and prone to postoperative recurrence; therefore, the surgeries are associated with significant mortality [1, 3]. Moreover, extracellular extension and cavernous sinus invasion (evaluated by Knosp

Aleksandra Gilis-Januszewska, MD, PhD, Department of Endocrinology, Jagiellonian University Medical College, ul. Jakubowskiego 2, 30–688 Kraków, Poland, tel: +48 12 400 23 00; email: myjanusz@cyfronet.pl, aleksandra.gilis-januszewska@uj.edu.pl

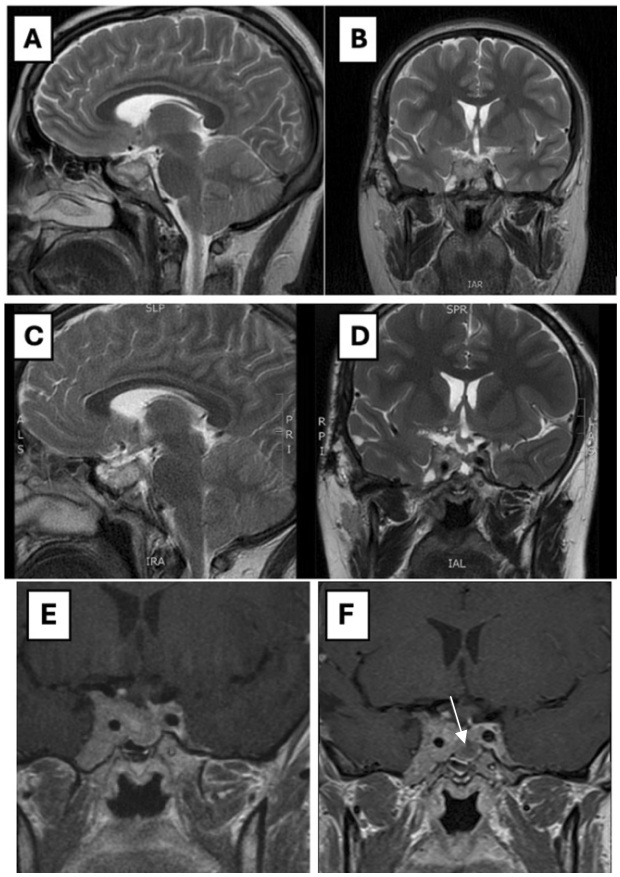

Figure 1A, B. *Sagittal T2 (***A***) and coronal T2 (***B***) magnetic resonance imaging (MRI) (July 2022) showing pituitary tumour (38 × 34 × 33 mm) infiltrating the right cavernous sinus and right optic nerve;* **C, D.** *Sagittal T2 (***C***) and coronal T2 (***D***) MRI (July 2023) showing stable dimensions of the tumour after pasireotide implementation;* **E, F.** *Coronal T1 MRI (July 2022) and coronal T1 MRI (July 2024) comparing the part of the tumour without (***E***) and with (***F***) a cystic degeneration of the tumour (arrow)*

classification) are associated with lower remission rates [3]. The prognostic factor associated with early remission after transsphenoidal surgery was lower prolactin concentration on the first postoperative day [3]. The current consensus is that temozolomide is usually recommended as a treatment option for aggressive prolactinoma with persistent growth [2]. However, there is increasing evidence that pasireotide can be successfully introduced due to its potential antitumor and analgesic effect [4, 5]. This case emphasises that GPs require an individualised therapeutic approach. Pharmacological therapy with pasireotide in DA-resistant GPs should be regarded as the first-line treatment. Alleviation of headaches, decreased prolactin, tumour stabilisation, and cystic degeneration are considered satisfactory outcomes [4, 5]. Further studies should be conducted to evaluate the effectiveness of pasireotide in GPs.

References

1. Maiter D, Delgrange E. Therapy of endocrine disease: the challenges in managing giant prolactinomas. Eur J Endocrinol. 2014; 170(6): R213–R227, doi: 10.1530/EJE-14-0013, indexed in Pubmed: 24536090.
2. Petersenn S, Fleseriu M, Casanueva FF, et al. Diagnosis and management of prolactin-secreting pituitary adenomas: a Pituitary Society international Consensus Statement. Nat Rev Endocrinol. 2023; 19(12): 722–740, doi: 10.1038/s41574-023-00886-5, indexed in Pubmed: 37670148.
3. Zielinski G, Ozdarski M, Maksymowicz M, et al. Prolactinomas: Prognostic Factors of Early Remission After Transsphenoidal Surgery. Front Endocrinol (Lausanne). 2020; 11: 439, doi: 10.3389/fendo.2020.00439, indexed in Pubmed: 32733387.
4. Lasolle H, Vasiljevic A, Borson-Chazot F, et al. Pasireotide: A potential therapeutic alternative for resistant prolactinoma. Ann Endocrinol (Paris). 2019; 80(2): 84–88, doi: 10.1016/j.ando.2018.07.013, indexed in Pubmed: 30318256.
5. Coopmans EC, van Meyel SWF, Pieterman KJ, et al. Excellent response to pasireotide therapy in an aggressive and dopamine-resistant prolactinoma. Eur J Endocrinol. 2019; 181(2): K21–K27, doi: 10.1530/EJE-19-0279, indexed in Pubmed: 31167168.