

Obrazy w onkologii / Pictures in oncology

An extrapleural solitary fibrous tumor with low metastatic potential in a young female

Przemysław J. Cuber^{1, 2}, Tomasz Wojewoda^{1, 2}, Wojciech M. Wysocki^{1, 2, 3}

¹Chair of Surgery, Faculty of Medicine and Health Sciences, Andrzej Frycz Modrzewski Krakow University, Krakow, Poland ²Department of General, Oncological and Vascular Surgery, 5th Military Clinical Hospital in Krakow, Krakow, Poland ³Scientific Editorial Office, Maria Sklodowska-Curie National Research Institute of Oncology, Warsaw, Poland

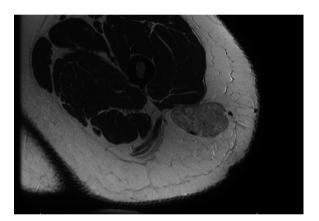

Figure 1. In the upper-posterior portion of the thigh, a well-circumscribed 5 cm tumor adjacent to the fascia can be seen

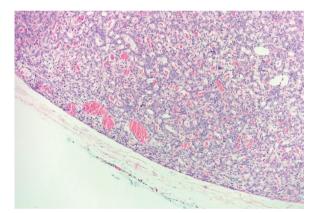

Figure 2. A microscopic image of a solitary fibrous tumor of the thigh (courtesy of Dariusz Pabis, MD)

Solitary fibrous tumors (SFT) for decades were reported only in the pleura (until the 1990s) and were considered a histomorphological entity similar to hemangiopericytoma. Currently both these neoplasms are merged together by the WHO and defined as fibroblastic neoplasms with intermediate behavior, rarely metastasizing [1].

A 25-year-old female with a 5 cm tumor on her thigh, adjacent but superficial to the fascia, with high vasculature as seen on the MRI (fig. 1), underwent a wide local excision for suspected sarcoma. Pathology reported SFT with low metastatic potential as based on the WHO risk criteria (age = 0, mitotic index = 2, tumor size = 0, necrosis = 0; altogether 2 points). Surgery was R0, with the tumor capsule intact (fig. 2). The presence of *STAT6* nuclear staining is characteristic for SFT.

Thorax (30%), meninges, (27%) and abdomen (20%) are leading locations for SFT; SFT occurs mainly >50 years (40–70). Extra-pleural locations warrant a careful pathological work-out to rule out other more frequent soft tissue tumors. A recurrence of any SFT variant is always possible, with a risk of de-differentiation [2].

References

- Tariq MU, Din NUd, Abdul-Ghafar J, et al. The many faces of solitary fibrous tumor; diversity of histological features, differential diagnosis and role of molecular studies and surrogate markers in avoiding misdiagnosis and predicting the behavior. Diagn Pathol. 2021; 16(1): 32, doi: 10.1186/s13000-021-01095-2, indexed in Pubmed: 33879215.
- Martin-Broto J, Mondaza-Hernandez JL, Moura DS, et al. A Comprehensive Review on Solitary Fibrous Tumor: New Insights for New Horizons.
 Cancers (Basel). 2021; 13(12), doi: 10.3390/cancers13122913, indexed in Pubmed: 34200924.

Jak cytować / How to cite:

 $Cuber PJ, Wojewoda T, Wysocki WM. \textbf{\textit{An extrapleural solitary fibrous tumor with low metastatic potential in a young female}. NOWOTWORY J Oncol 2022; 72: 130.$